

AD \_\_\_\_\_

Award Number: DAMD17-02-1-0667

TITLE: Pathogenesis of Ovarian Serous Carcinoma as the Basis  
for Immunologic Directed Diagnosis and Treatment

SUBTITLE: Project 1 - Molecular Characterization of Ovarian  
Serous Tumors Developing Along Different Pathways

PRINCIPAL INVESTIGATOR: Robert J. Kurman, Ph.D.  
Ie-Ming Shih

CONTRACTING ORGANIZATION: The Johns Hopkins University  
Baltimore, Maryland 21205

REPORT DATE: August 2003

TYPE OF REPORT: Annual

PREPARED FOR: U.S. Army Medical Research and Materiel Command  
Fort Detrick, Maryland 21702-5012

DISTRIBUTION STATEMENT: Approved for Public Release;  
Distribution Unlimited

The views, opinions and/or findings contained in this report are those of the author(s) and should not be construed as an official Department of the Army position, policy or decision unless so designated by other documentation.

20040311 134

**REPORT DOCUMENTATION PAGE**Form Approved  
OMB No. 074-0188

Public reporting burden for this collection of information is estimated to average 1 hour per response, including the time for reviewing instructions, searching existing data sources, gathering and maintaining the data needed, and completing and reviewing this collection of information. Send comments regarding this burden estimate or any other aspect of this collection of information, including suggestions for reducing this burden to Washington Headquarters Services, Directorate for Information Operations and Reports, 1215 Jefferson Davis Highway, Suite 1204, Arlington, VA 22202-4302, and to the Office of Management and Budget, Paperwork Reduction Project (0704-0188), Washington, DC 20503

<b>1. AGENCY USE ONLY</b> (Leave blank)		<b>2. REPORT DATE</b> August 2003	<b>3. REPORT TYPE AND DATES COVERED</b> Annual (1 Aug 02-31 Jul 03)	
<b>4. TITLE AND SUBTITLE</b> Pathogenesis of Ovarian Serous Carcinoma as the Basis for Immunologic Directed Diagnosis and Treatment: Project 1 - Molecular Characterization of Ovarian Serous Tumors Developing Along Different Pathways			<b>5. FUNDING NUMBERS</b> DAMD17-02-1-0667	
<b>6. AUTHOR(S)</b> Robert J. Kurman, Ph.D. Ie-Ming Shih				
<b>7. PERFORMING ORGANIZATION NAME(S) AND ADDRESS(ES)</b> The Johns Hopkins University Baltimore, Maryland 21205  E-Mail: ishih@jhmi.edu			<b>8. PERFORMING ORGANIZATION REPORT NUMBER</b>	
<b>9. SPONSORING / MONITORING AGENCY NAME(S) AND ADDRESS(ES)</b> U.S. Army Medical Research and Materiel Command Fort Detrick, Maryland 21702-5012			<b>10. SPONSORING / MONITORING AGENCY REPORT NUMBER</b>	
<b>11. SUPPLEMENTARY NOTES</b>				
<b>12a. DISTRIBUTION / AVAILABILITY STATEMENT</b> Approved for Public Release; Distribution Unlimited				<b>12b. DISTRIBUTION CODE</b>
<b>13. ABSTRACT (Maximum 200 Words)</b> <p>The purpose of this study is to elucidate the pathogenesis of serous carcinoma by identifying the molecular genetic changes and preferentially expressed genes of different histological types of serous neoplasms. We hypothesize that the development of serous carcinoma proceeds along two main pathways: one is rapid progression from ovarian surface epithelium to high-grade serous carcinoma without well-established morphological precursors ("de novo" pathway) and the other is a gradual development from borderline tumors, to non-invasive micropapillary serous carcinomas then to low-grade carcinomas (stepwise pathway). The first pathway results in a high-grade neoplasm (conventional serous carcinoma) and the second leads to the development of a low-grade indolent tumor. Both types of carcinomas and the putative precursor lesions of invasive MPSC are characterized by distinctive molecular genetic alterations and specific gene expression. We identified that mutations in <i>KRAS</i> and <i>BRAF</i> genes characterized the development of low-grade serous carcinomas. Expression of HLA-G molecule and high level of chromosomal instability were confined to high-grade serous carcinomas. This project, designed to test our proposed model of diverse pathways in the pathogenesis of ovarian serous carcinoma, provides an etiologic basis for the other two projects.</p>				
<b>14. SUBJECT TERMS</b> Ovary, carcinoma, development, pathway, molecular genetics				<b>15. NUMBER OF PAGES</b> 43
				<b>16. PRICE CODE</b>
<b>17. SECURITY CLASSIFICATION OF REPORT</b> Unclassified	<b>18. SECURITY CLASSIFICATION OF THIS PAGE</b> Unclassified	<b>19. SECURITY CLASSIFICATION OF ABSTRACT</b> Unclassified	<b>20. LIMITATION OF ABSTRACT</b> Unlimited	

## Table of Contents

Cover.....	1
SF 298.....	2
Table of Contents.....	3
Introduction.....	4
Body.....	5
Key Research Accomplishments.....	7
Reportable Outcomes.....	8
Conclusions.....	9
References.....	10
Appendices.....	11

## INTRODUCTION

The objective of this proposal is to elucidate the pathogenesis of serous carcinoma by identifying the molecular genetic changes and preferentially expressed genes of different histological types of serous neoplasms. We hypothesize that the development of serous carcinoma proceeds along two main pathways: one is rapid progression from ovarian surface epithelium to conventional serous carcinoma without well-established morphological precursors ("de novo" pathway) and the other is a gradual development from serous borderline tumor (atypical proliferative tumor), to non-invasive micropapillary serous carcinoma then to invasive micropapillary serous carcinoma (stepwise pathway). The first pathway results in a high-grade neoplasm (conventional serous carcinoma) and the second leads to the development of a low-grade indolent tumor (invasive micropapillary serous carcinoma). Both types of carcinomas and the putative precursor lesions of invasive micropapillary serous carcinoma are characterized by distinctive molecular genetic alterations and specific gene expression. This project, designed to test our proposed model of diverse pathways in the pathogenesis of ovarian serous carcinoma, provides an etiologic basis for the other two projects in this proposal. Although many genes are altered during tumorigenesis, only a few are truly critical for tumor progression. Identifying these genes holds promise for the development of new diagnostic assays and immunology-directed treatment for patients with different types of serous carcinoma.

## BODY

There are no substantial changes or modifications of the original statements. The accomplishments associated with each task outlined in the approved statement of work are detailed, point by point in the followings.

### **Task 1: To characterize the molecular genetic alterations of ovarian serous tumors developing along two different pathways.**

We have collected more than 150 cases of ovarian serous neoplasms, microdissected tumors from paraffin sections and performed DNA extraction for molecular genetic analysis. We have designed, synthesized, and tested 35 pairs of the molecular beacons for Digital SNP analysis. Then, we have applied Digital SNP analysis on 145 tumors including high-grade serous carcinomas, low-grade (invasive micropapillary) serous carcinomas, non-invasive micropapillary serous carcinomas, and atypical proliferative serous tumors. As described in the original statement (aim 1), we performed mutational analysis of *KRAS* in ovarian tumors. Part of the results have been published in the *Am J Pathol* and please see the attached reprint for details (Singer et al., 2002). Briefly, this study was undertaken to analyze genetic alterations in 108 sporadic serous ovarian neoplasms in order to elucidate ovarian serous carcinogenesis. Our results demonstrate that *KRAS* mutations occur in approximately 50% of serous borderline tumors, non-invasive micropapillary serous carcinomas and low-grade (invasive micropapillary) serous carcinomas, which represent a morphological continuum of tumor progression. Moreover, progressive increase in the degree of allelic imbalance of chromosomes 1p, 5q, 8p, 18q, 22q and Xp was observed comparing serous borderline tumors to noninvasive and invasive micropapillary serous carcinomas. In contrast, high-grade (conventional serous carcinoma) tumors contained wild-type *KRAS* in all 23 cases studied and a high frequency of allelic imbalance even in small (early) primary tumors similar to that found in advanced stage tumors. Based on these findings, we propose a dualistic model for ovarian serous carcinogenesis. One pathway involves a stepwise progression from SBT to noninvasive and then invasive micropapillary serous carcinoma (low-grade serous carcinoma). The other pathway is characterized by rapid progression from the ovarian surface epithelium or inclusion cysts to a conventional (high-grade) serous carcinoma. To extend our findings, we further analyze ovarian serous tumors for the mutational status of *BRAF* gene which is a downstream target of *KRAS*. This part of study has been published in *J Natl Cancer Inst* and please see the attached reprint for details (Singer et al., 2003a). Briefly, activating mutations in *KRAS* and one of its downstream mediators, *BRAF*, have been identified in a variety of human cancers (Davies et al., 2002) (Cohen et al., 2003). To determine the significance of mutations in *BRAF* and *KRAS*, we performed mutational analysis of both genes in 182 ovarian serous tumors. Mutations in either codon 599 of *BRAF* or codons 12 and 13 of *KRAS* occurred in 65.2% of invasive micropapillary serous carcinoma, an indolent low-grade tumor, and in 60.8% of its precursor lesions (serous borderline tumors). *BRAF* mutations were found only in tumors with wild-type *KRAS*. In contrast, none of the 72 conventional aggressive high-grade serous carcinomas contained *BRAF* or *KRAS* mutations. Our results indicate that *BRAF* and *KRAS* mutations are predominantly confined to low-grade ovarian serous carcinoma (invasive micropapillary serous carcinoma) and its precursors. In addition to *KRAS* and *BRAF* mutations, we have started analyzing p53 mutations in low-grade (invasive micropapillary) serous carcinomas and compare them to high-grade serous carcinomas. Although p53 mutational status has been extensively studied in ovarian tumors, it has never been assessed in low-grade serous carcinomas. During the experiments, we experienced some difficulty in obtaining sufficient amount of genomic DNA from paraffin sections for sequencing analysis. This is probably due to the fact that the bulk of DNA has been degraded in paraffin sections. Therefore, we will purify more DNA from extra paraffin sections.

### **Task 2: To identify the genes preferentially expressed in the serous carcinomas.**

For serial analysis of gene expression (SAGE), we have prepared the RNA from 3 non-invasive and 3 invasive micropapillary serous carcinomas. The construction of SAGE libraries will start from the 2<sup>nd</sup> fiscal year of the grant-funding period. Besides having mutations in different genes, both low-grade and high-grade serous carcinomas are characterized by distinct gene expression profiles. Using cDNA microarray analysis (as an alternative approach to complement SAGE as described in the original aim), we have identified HLA-G overexpression in high-grade but not in low-grade serous carcinoma. This part of study has been published in *Clin Cancer Res* (Singer et al., 2003b) and please refer to the attached preprint manuscript for details. The validation and clinical application of HLA-G expression will be described in the next section (Task 3).

**Task 3: To validate the candidate genes and assess their biological significance in the development of serous carcinoma.**

We have validated one of the candidate genes, HLA-G, in ovarian serous tumors and sought for the clinical application of this marker (Singer et al., 2003b). The HLA-G immunoreactivity ranging from focal to diffuse was detected in 45 of 74 (61%) high-grade ovarian serous carcinomas but in none of the 18 low-grade serous carcinomas or 26 serous borderline tumors (atypical proliferative tumors and non-invasive micropapillary serous carcinomas) that were studied. The differential expression of HLA-G in high-grade but not low-grade serous carcinomas may have biological significance as HLA-G appears to facilitate tumor cell evasion of the immune system by protecting the malignant cells from lysis by natural killer cells (Urošević et al., 2002). This finding is similar to the HLA-G expression observed in large cell carcinoma of the lung that is associated with a poor outcome as compared with absence of expression in carcinomas with a better prognosis (Urošević et al., 2001). HLA-G staining was not detected in a wide variety of normal tissues including ovarian surface epithelium and normal breast tissue. RT-PCR demonstrated the presence of HLA-G5 isoform in all tumor samples expressing HLA-G. ELISA was performed to measure the sHLA-G in 42 malignant and 18 benign ascites supernatants. sHLA-G levels were significantly higher in malignant ascites than in benign controls ( $p < 0.001$ ). We found that the area under the receiver-operating characteristic (ROC) curve for sHLA-G was 0.95 for malignant versus benign ascites specimens. At 100% specificity, the highest sensitivity to detect a malignant ascites was 78% (95% CI, 68% - 88%) at a cutoff of 13 ng/ml. In summary, our findings suggest that measurement of sHLA-G is a useful molecular adjunct to cytology in the differential diagnosis of malignant versus benign peritoneal ascites.

One of the key resources to succeed in the Task 3 is the tissue microarrays. So far, ovarian cancer tissue microarrays (a total of 8 blocks with 1.5 mm punches) have been established in our laboratory. These tissue microarrays contain high-grade serous carcinomas, low-grade (invasive micropapillary) serous carcinomas, non-invasive micropapillary serous carcinomas, atypical proliferative serous tumors, serous cystadenomas and normal ovarian surface. These microarrays will be used for future molecular genetic studies and immunohistochemistry.

## KEY RESEARCH ACCOMPLISHMENTS

- Provide molecular genetic evidence to support the hypothesis of the dualistic pathway in the development of ovarian serous carcinoma.
- Mutations of *KRAS* and *BRAF* characterize the development of low-grade (invasive micropapillary) serous carcinomas.
- High-grade but not low-grade serous carcinomas overexpress HLA-G which could serve a marker for detection of malignant neoplasms including ovarian cancer in ascites.
- Generations of ovarian tumor tissue arrays including a whole spectrum of lesions and normal tissues that could serve as an important research tool for this program project and others in ovarian cancer research.

## REPORTABLE OUTCOMES

### Articles published:

Singer G, Oldt 3rd R, Cohen Y, Wang B, Sidransky D, Kurman RJ, Shih IM. Mutations in BRAF and KRAS Ras characterize the development of low-grade ovarian serous carcinoma. J Natl Can Inst, 95:484-486, 2003.

Singer G, Kurman RJ, Chang H-W, Cho SKR, Shih IM. Diverse tumorigenic pathways in ovarian serous carcinoma. Am J Pathol, 160:1223-1228, 2002.

Singer G, Shih IM, Truskinovsky A, Umudum H, Kurman RJ. Mutational analysis of K-ras segregates ovarian serous carcinomas into two types: Invasive MPSC (a low-grade tumor) and conventional serous carcinoma (a high-grade tumor). Int J Gynecol Pathol, 22:37-41, 2003.

Singer G, Rebmann V, Chen Y-C, Cheng C-C, Liu H-T, Ali SZ, Reinsberg J, McMaster MT, Pfeiffer K, Chan DW, Wardelmann E, Grosse-Wilde H, Kurman RJ, Shih I-M. HLA-G is a potential tumor marker in malignant effusion. Clin Cancer Res, Oct 1 issue, 2003.

### Article submitted for review:

Shih I-M, Kurman RJ. Ovarian tumorigenesis- a proposed model based on morphologic and molecular genetic analysis. Submitted.

### Research resource:

Ovarian tumor tissue microarrays- TMA 64, 65, 66, 209, 210, 211, 212, 213.

### Trainees who received awards using this funding resource:

Robert J. Oldt III, undergraduate student, Johns Hopkins University, recipient of the Provost Award, 2002 (advisor: I-M Shih) and Howard Hughes Undergraduate Research Award, 2003 (advisor: I-M Shih), Johns Hopkins University. Research topic: The dualistic pathway of ovarian cancer development.



## CONCLUSIONS

**Summary of the accomplished research findings:** Ovarian epithelial tumors are the most common type of ovarian cancer and are the most lethal gynecologic malignancy. Based on clinicopathological and molecular observations, we propose a new model for their development. In this model, ovarian serous tumors are divided into two categories designated low-grade and high-grade tumors which correspond to two main pathways of tumorigenesis. Low-grade neoplasms arise in a stepwise fashion from borderline tumors whereas high-grade tumors arise from ovarian surface epithelium or inclusion cysts for which morphologically recognizable precursor lesions have not been identified, so-called “de novo” development. Low-grade tumors are associated with distinct molecular changes that are rarely found in high-grade tumors, such as *BRAF* and *KRAS* mutations. There are very limited data on the molecular alterations associated with Type II tumors and one of the objectives in this proposal is thus to identify the molecular alterations that contribute to the development of high-grade tumors.

**Implications and significance of the accomplished research findings:** This model of carcinogenesis in ovarian serous tumors reconciles the relationship of borderline tumors to invasive carcinoma and provides a morphologic and molecular framework for studies aimed at elucidating the pathogenesis of ovarian cancer. Identification and characterization of the panoply of molecular changes associated with ovarian carcinogenesis will facilitate development of diagnostic tests for early detection of ovarian cancer and for the development of novel therapies aimed at blocking key growth-signaling pathways.

## REFERENCES

- Cohen, Y., Zhao, X. M., Mambo, E., Guo, Z., Wu, G., Trink, B., and Sidransky, D. (2003). BRAF mutation occurs in a majority of papillary thyroid carcinoma., *J Natl Cancer Inst* *in press*.
- Davies, H., Bignell, G. R., Cox, C., Stephens, P., Edkins, S., Clegg, S., Teague, J., Woffendin, H., Garnett, M. J., Bottomley, W., *et al.* (2002). Mutations of the BRAF gene in human cancer, *Nature* *417*, 949-54.
- Singer, G., Kurman, R. J., Chang, H.-W., Cho, S. K. R., and Shih, I.-M. (2002). Diverse tumorigenic pathways in ovarian serous carcinoma, *Am J Pathol* *160*, 1223-1228.
- Singer, G., Oldt, R., 3rd, Cohen, Y., Wang, B. G., Sidransky, D., Kurman, R. J., and Shih, I.-M. (2003a). Mutations in BRAF and KRAS characterize the development of low-grade ovarian serous carcinoma, *J Natl Cancer Inst* *95*, 484-6.
- Singer, G., Rebmann, V., Y-C, C., Liu, H.-T., Ali, S. Z., Reinsberg, J., McMaster, M., Pfeiffer, K., Chan, D. W., Wardelmann, E., *et al.* (2003b). HLA-G is a potential tumor marker in malignant ascites, *Clin Cancer Res* *in press*.
- Urosevic, M., Kurrer, M. O., Kamarashev, J., Mueller, B., Weder, W., Burg, G., Stahel, R. A., Dummer, R., and Trojan, A. (2001). Human leukocyte antigen G up-regulation in lung cancer associates with high-grade histology, human leukocyte antigen class I loss and interleukin-10 production, *Am J Pathol* *159*, 817-24.
- Urosevic, M., Willers, J., Mueller, B., Kempf, W., Burg, G., and Dummer, R. (2002). HLA-G protein up-regulation in primary cutaneous lymphomas is associated with interleukin-10 expression in large cell T-cell lymphomas and indolent B-cell lymphomas, *Blood* *99*, 609-17.

## APPENDICES

### Publications:

Singer G, Oldt 3rd R, Cohen Y, Wang B, Sidransky D, Kurman RJ, Shih IM. Mutations in BRAF and KRAS Ras characterize the development of low-grade ovarian serous carcinoma. *J Natl Can Inst*, 95:484-486, 2003.

Singer G, Kurman RJ, Chang H-W, Cho SKR, Shih IM. Diverse tumorigenic pathways in ovarian serous carcinoma. *Am J Pathol*, 160:1223-1228, 2002.

Singer G, Shih IM, Truskinovsky A, Umudum H, Kurman RJ. Mutational analysis of K-ras segregates ovarian serous carcinomas into two types: Invasive MPSC (a low-grade tumor) and conventional serous carcinoma (a high-grade tumor). *Int J Gynecol Pathol*, 22:37-41, 2003.

Singer G, Rebmann V, Chen Y-C, Cheng C-C, Liu H-T, Ali SZ, Reinsberg J, McMaster MT, Pfeiffer K, Chan DW, Wardelmann E, Grosse-Wilde H, Kurman RJ, Shih I-M. HLA-G is a potential tumor marker in malignant effusion. *Clin Cancer Res*, Oct. 1 issue, 2003.

## BRIEF COMMUNICATION

### Mutations in BRAF and KRAS Characterize the Development of Low-Grade Ovarian Serous Carcinoma

Gad Singer, Robert Oldt III,  
Yoram Cohen, Brant G. Wang,  
David Sidransky, Robert J. Kurman,  
Ie-Ming Shih

Activating mutations in KRAS and in one of its downstream mediators, BRAF, have been identified in a variety of human cancers. To determine the role of mutations in BRAF and KRAS in ovarian carcinoma, we analyzed both genes for three common mutations (at codon 599 of BRAF and codons 12 and 13 of KRAS). Mutations in either codon 599 of BRAF or codons 12 and 13 of KRAS occurred in 15 of 22 (68%) invasive micropapillary serous carcinomas (MPSCs; low-grade tumors) and in 31 of 51 (61%) serous borderline tumors (precursor lesions to invasive MPSCs). None of the tumors contained a mutation in both BRAF and KRAS. In contrast, none of the 72 conventional aggressive high-grade serous carcinomas analyzed contained the BRAF codon 599 mutation or either of the two KRAS mutations. The apparent restriction of these BRAF and KRAS mutations to low-grade serous ovarian carcinoma and its precursors suggests that low-grade and high-grade ovarian serous carcinomas develop through independent pathways. [*J Natl Cancer Inst* 2003; 95:484-6]

The kinase cascade involving RAS, RAF, mitogen/extracellular signal-regulated kinase (MEK), extracellular signal-regulated kinase (ERK), and mitogen-activated protein kinase (MAPK) mediates the transmission of growth signals into the nucleus (1). One of the three RAF members, BRAF, has been

recently reported to be activated by somatic mutation in many human cancers, with mutations in BRAF occurring at a particularly high rate in cutaneous melanoma and papillary carcinoma of the thyroid (2,3). All known BRAF mutations occur within the kinase domain, with a single substitution of A for the T at nucleotide position 1796 (1796T/A) accounting for at least 80% of BRAF mutations (2,4,5). This mutation converts a valine residue at amino acid position 599 to a glutamic acid (V599E); the mutant protein has elevated kinase activity and is able to transform NIH3T3 cells independent of RAS function (2). Similarly, activating mutations in codons 12 and 13 of KRAS occur frequently in carcinomas and result in constitutive activation of KRAS that contributes to tumorigenesis (1).

To investigate the role of BRAF and KRAS mutations in ovarian carcinoma, we analyzed different types of ovarian carcinomas for three common mutations in these genes—the BRAF mutation at codon 599 and the KRAS mutations at codons 12 and 13. Ovarian carcinoma, one of the major cancer types and the most lethal gynecologic malignancy, comprises a heterogeneous group of tumors with distinctly different histologic types, molecular features, and clinical behavior (6-8). The most common type of ovarian cancer is serous carcinoma which, in our previous study (9), we further divided into high-grade conventional serous carcinoma and a low-grade tumor, invasive micropapillary serous carcinoma (MPSC). All serous carcinomas are believed to develop from ovarian surface epithelium or inclusion cysts (10). In contrast to conventional serous carcinoma, for which morphologically recognizable precursor lesions have not been identified, invasive MPSC develops in a stepwise fashion from a noninvasive group of neoplasms termed serous borderline tumors. Based on our extensive morphologic and molecular studies, serous borderline tumors include a benign precursor (atypical proliferative serous tumor) and a noninvasive carcinoma designated noninvasive MPSC (9,11-14). The non-serous types of ovarian carcinoma include endometrioid carcinoma and clear-cell carcinoma, which are less common than serous carcinoma and appear to develop from endometriosis (15).

Formalin-fixed, paraffin-embedded

tissue samples of 182 ovarian tumor tissues were obtained from the surgical pathology file of the Johns Hopkins Hospital. Genomic DNA was purified from the microdissected tumor component, as previously described (9). The ovarian tumors (51 serous borderline tumors, 21 invasive MPSCs, 69 conventional serous carcinomas, 21 endometrioid carcinomas, and 20 clear-cell carcinomas), three conventional serous carcinoma cell lines (SKOV-3, OVCAR-3 and HTB-75), and one primary culture of an invasive MPSC were analyzed for the codon 599 mutation in BRAF and the codon 12 and 13 mutations in KRAS. Five normal ovarian tissues and 10 serous cystadenomas were also included in the mutation analysis. The KRAS mutation status of some of the tumor samples (22 of the serous borderline tumors, 15 of the invasive MPSCs, and 20 of the conventional serous carcinomas) has already been reported (9). Waiver of patients' consent was approved by the local Institutional Review Board. All the cases were reviewed by three gynecologic pathologists (R. J. Kurman, G. Singer, and I.-M. Shih), who concurred with the diagnoses before microdissection.

Analysis of the 1796T/A status in BRAF was performed using a polymerase chain reaction (PCR)-based restriction fragment length polymorphism (RFLP) technique (3). For this method, the BRAF PCR product of exon 15, which contains nucleotide position 1796, was digested with TspR1 (New England Biolabs, Inc., Beverly, MA) at 65 °C for 3 hours. The PCR products were electrophoresed on a 10% polyacrylamide gel and were also sequenced to validate the RFLP results. As shown in Fig. 1, BRAF mutations were found

*Affiliations of authors:* G. Singer, R. Oldt III, B. G. Wang (Department of Pathology), Y. Cohen, D. Sidransky (Head and Neck Cancer Research Division), R. J. Kurman, I.-M. Shih (Departments of Pathology and Gynecology and Obstetrics), The Johns Hopkins University School of Medicine, Baltimore, MD.

*Correspondence to:* Ie-Ming Shih, M.D., Ph.D., Department of Pathology, The Johns Hopkins University School of Medicine, 418 N. Bond St., B-315, Baltimore, MD 21231 (e-mail: ishih@jhmi.edu).

See "Notes" following "References."

*Journal of the National Cancer Institute*, Vol. 95, No. 6, © Oxford University Press 2003, all rights reserved.



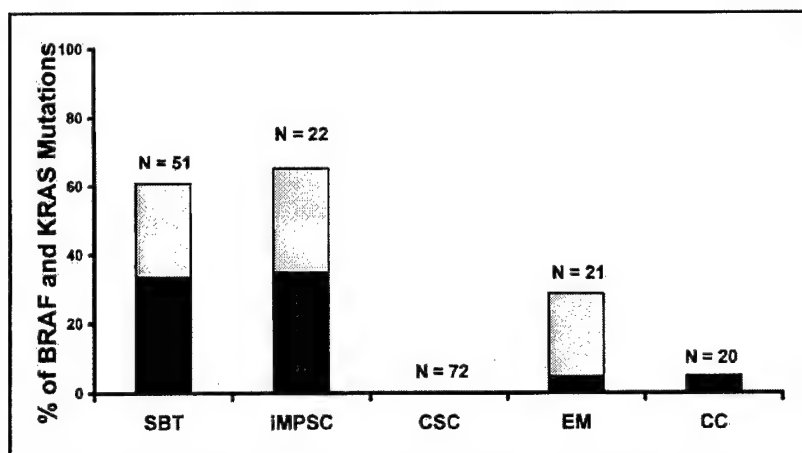

**Fig. 1.** Mutations of BRAF and KRAS in ovarian carcinomas. Mutational analysis of codon 599 of BRAF (gray bars) and codons 12 and 13 of KRAS (black bars) was performed in several types of ovarian neoplasm, including serous borderline tumors (SBT), invasive micropapillary serous carcinomas (IMPCSC, low-grade carcinomas), conventional high-grade serous carcinomas (CSC), endometrioid carcinomas (EM), and clear-cell carcinomas (CC). The number of tumors of each type that were analyzed is indicated. None of the tumors showed both BRAF and KRAS mutations. IMPCSCs and their precursor lesions, serous borderline tumors, demonstrate the highest frequency of mutations in BRAF and KRAS.

in 33% of the invasive MPSCs (including the primary culture of an invasive MPSC) and in 28% of their precursor lesions, serous borderline tumors. The BRAF mutation was not detected in the histologically normal-appearing cyst epithelium adjacent to a borderline tumor that contained the BRAF mutation (data not shown), indicating that BRAF mutations occur during progression of serous borderline tumors.

KRAS mutational status at codon 12 or 13 was analyzed either by digital PCR (9,16,17) or direct sequencing. In combination with our previous results (9), KRAS mutations were found in 35% of invasive MPSCs and 33% of serous borderline tumors. None of the tumors contained a mutation in both BRAF and KRAS; thus, considering the two genes together, a mutation in one of them was found in 68% of invasive MPSCs and in 61% of serous borderline tumors. There was no correlation between the presence of the BRAF or KRAS mutations and patient age, clinical stage, tumor size, and mismatch repair deficiency status (two-sided Spearman's rank-order correlation) (data not shown). In contrast to invasive MPSCs and their precursors, all 69 specimens of clinically aggressive conventional serous carcinomas, as well as three well-established cell lines, contained wild-type BRAF and KRAS sequences at the analyzed sites in both genes. As controls, all five normal ovarian tissues and all 10 serous cystadenomas

analyzed contained wild-type BRAF and KRAS.

The mutually exclusive nature of BRAF at codon 599 and KRAS mutations at codons 12 and 13 in ovarian carcinoma is consistent with a similar finding in melanoma and colorectal carcinoma and lends strong support for the view that BRAF and KRAS mutations have equivalent effects on tumorigenesis (2,5). Although the possibility that other members of the RAF family or downstream targets of RAF are mutated in conventional high-grade serous carcinomas must be investigated, it would appear that the development of high-grade conventional serous carcinomas involves a pathway distinct from the RAS signaling pathway. For example, mutations in TP53 are common in high-grade ovarian serous carcinomas (18).

We also analyzed codon 599 of BRAF and codons 12 and 13 of KRAS in less common, non-serous types of ovarian cancer, including endometrioid and clear-cell carcinomas. We did not include mucinous carcinomas involving the ovary because we had previously found that most such carcinomas are metastases from other primary sites (19,20). We detected BRAF mutations in 24% of endometrioid carcinomas but in none of the clear-cell carcinomas. No other gene has such a high mutation rate in ovarian endometrioid carcinomas, except PTEN, which is mutated in 20% of ovarian endometrioid carcinomas (21).

Only one clear-cell carcinoma and one endometrioid carcinoma had a KRAS mutation. This finding is similar to that in a previous report, which also analyzed KRAS in a small number of cases (22). Again, among the tumors we analyzed, the BRAF mutation and KRAS mutations were never both present in the same tumor.

Our results demonstrate that the mutational status of BRAF and KRAS is distinctly different among various histologic types of ovarian serous carcinoma, occurring most frequently in invasive MPSC, a clinically indolent neoplasm, and its precursors, serous borderline tumors. Thus, it appears that different histologic types of ovarian carcinomas have distinctive molecular pathways in tumor development. In addition, our analysis has extended a previous finding of BRAF mutations in four of 10 "low malignant potential" and one of 25 "malignant epithelial" ovarian neoplasms (2). Our results also have potential implications for the treatment of invasive MPSC; such lesions, unlike conventional high-grade serous carcinomas, generally do not respond well to conventional chemotherapy. Conceivably, blocking KRAS-BRAF signaling may provide more effective therapy (2).

## REFERENCES

- (1) Peyssonnaud C, Eychene A. The Raf/MEK/ERK pathway: new concepts of activation. *Biol Cell* 2001;93:53-62.
- (2) Davies H, Bignell GR, Cox C, Stephens P, Edkins S, Clegg S, et al. Mutations of the BRAF gene in human cancer. *Nature* 2002; 417:949-54.
- (3) Cohen Y, Zhao XM, Mambo E, Guo Z, Wu G, Trink B, et al. BRAF mutation occurs in a majority of papillary thyroid carcinoma. *J Natl Cancer Inst*. In press 2003.
- (4) Pollock PM, Meltzer PS. A genome-based strategy uncovers frequent BRAF mutations in melanoma. *Cancer Cell* 2002;2:5-7.
- (5) Rajagopalan H, Bardelli A, Lengauer C, Kinzler KW, Vogelstein B, Velculescu VE. Tumorigenesis: RAF/RAS oncogenes and mismatch-repair status. *Nature* 2002;418: 934.
- (6) Schwartz DR, Kardias SL, Shedden KA, Kuick R, Michailidis G, Taylor JM, et al. Gene expression in ovarian cancer reflects both morphology and biological behavior, distinguishing clear cell from other poor-prognosis ovarian carcinomas. *Cancer Res* 2002;62:4722-9.
- (7) Hough CD, Sherman-Baust CA, Pizer ES, Montz FJ, Im DD, Rosenshein NB, et al. Large-scale serial analysis of gene expression reveals genes differentially expressed in ovarian cancer. *Cancer Res* 2000;60:6281-7.

- (8) Sugiyama T, Kamura T, Kigawa J, Terakawa N, Kikuchi Y, Kita T, et al. Clinical characteristics of clear cell carcinoma of the ovary: a distinct histologic type with poor prognosis and resistance to platinum-based chemotherapy. *Cancer* 2000;88:2584-9.
- (9) Singer G, Kurman RJ, Chang HW, Cho SK, Shih IM. Diverse tumorigenic pathways in ovarian serous carcinoma. *Am J Pathol* 2002;160:1223-8.
- (10) Auersperg N, Edelson MI, Mok SC, Johnson SW, Hamilton TC. The biology of ovarian cancer. *Semin Oncol* 1998;25:281-304.
- (11) Seidman JD, Kurman RJ. Ovarian serous borderline tumors: a critical review of the literature with emphasis on prognostic indicators. *Hum Pathol* 2000;31:539-57.
- (12) Seidman JD, Kurman RJ. Subclassification of serous borderline tumors of the ovary into benign and malignant types. A clinicopathologic study of 65 advanced stage cases. *Am J Surg Pathol* 1996;20:1331-45.
- (13) Burks RT, Sherman ME, Kurman RJ. Micropapillary serous carcinoma of the ovary. A distinctive low-grade carcinoma related to serous borderline tumors. *Am J Surg Pathol* 1996;20:1319-30.
- (14) Sehdev AE, Sehdev PS, Kurman RJ. Noninvasive and invasive micropapillary serous carcinoma of the ovary: a clinicopathologic analysis of 135 cases. *Am J Surg Pathol*. In press 2003.
- (15) Stern RC, Dash R, Bentley RC, Snyder MJ, Haney AF, Robboy SJ. Malignancy in endometriosis: frequency and comparison of ovarian and extraovarian types. *Int J Gynecol Pathol* 2001;20:133-9.
- (16) Vogelstein B, Kinzler KW. Digital PCR. *Proc Natl Acad Sci U S A* 1999;96:9236-41.
- (17) Shih IM, Yan H, Speyrer D, Shmookler BM, Sugarbaker PH, Ronnett BM. Molecular genetic analysis of appendiceal mucinous adenomas in identical twins, including one with pseudomyxoma peritonei. *Am J Surg Pathol* 2001;25:1095-9.
- (18) Milner BJ, Allan LA, Eccles DM, Kitchener HC, Leonard RC, Kelly KF, et al. p53 mutation is a common genetic event in ovarian carcinoma. *Cancer Res* 1993;53:2128-32.
- (19) Riopel MA, Ronnett BM, Kurman RJ. Evaluation of diagnostic criteria and behavior of ovarian intestinal-type mucinous tumors: atypical proliferative (borderline) tumors and intraepithelial, microinvasive, invasive, and metastatic carcinomas. *Am J Surg Pathol* 1999;23:617-35.
- (20) Seidman JD, Kurman RJ, Ronnett BM. Primary and metastatic mucinous adenocarcinomas in the ovaries: incidence in routine practice with a new approach to improve intraoperative diagnosis. *Am J Surg Pathol*. In press 2003.
- (21) Sato N, Tsunoda H, Nishida M, Morishita Y, Takimoto Y, Kubo T, et al. Loss of heterozygosity on 10q23.3 and mutation of the tumor suppressor gene PTEN in benign endometrial cyst of the ovary: possible sequence progression from benign endometrial cyst to endometrioid carcinoma and clear cell carcinoma of the ovary. *Cancer Res* 2000;60:7052-6.
- (22) Hough CD, Cho KR, Zonderman AB, Schwartz DR, Morin PJ. Coordinately up-regulated genes in ovarian cancer. *Cancer Res* 2001;61:3869-76.

## NOTES

G. Singer, R. Oldt III, and Y. Cohen contributed equally to this work.

Supported by research grant OC010017 from the Department of Defense; Public Health Service grant CA97527 from the National Cancer Institute, National Institutes of Health, Department of Health and Human Services; and the Swiss National Science Foundation (GS).

Manuscript received September 23, 2002; revised January 7, 2003; accepted January 15, 2003.

# Short Communication

## Diverse Tumorigenic Pathways in Ovarian Serous Carcinoma

Gad Singer\*, Robert J. Kurman,\*†  
Hsueh-Wei Chang,\* Sarah K.R. Cho,\* and  
Ie-Ming Shih\*

From the Departments of Pathology\* and Gynecology and  
Obstetrics,† The Johns Hopkins University School of Medicine,  
Baltimore, Maryland

**This study was undertaken to analyze genetic alterations in 108 sporadic serous ovarian neoplasms to elucidate ovarian serous carcinogenesis. Our results demonstrate that K-ras mutations occur in approximately 50% of serous borderline tumors (SBTs), non-invasive micropapillary serous carcinomas (MPSCs), and invasive micropapillary serous carcinomas, which represent a morphological continuum of tumor progression. Moreover, progressive increase in the degree of allelic imbalance of chromosomes 1p, 5q, 8p, 18q, 22q, and Xp was observed comparing serous borderline tumors to noninvasive and invasive micropapillary serous carcinomas. In contrast, high-grade (conventional serous carcinoma) tumors contained wild-type K-ras in all 23 cases studied and a high frequency of allelic imbalance even in small (early) primary tumors similar to that found in advanced stage tumors. Based on these findings, we propose a dualistic model for ovarian serous carcinogenesis. One pathway involves a stepwise progression from SBT to noninvasive and then invasive MPSC. The other pathway is characterized by rapid progression from the ovarian surface epithelium or inclusion cysts to a conventional (high-grade) serous carcinoma. (*Am J Pathol* 2002, 160:1223-1228)**

Serous carcinoma is the most common type of ovarian cancer and is the most lethal gynecologic malignancy. Delineation of the molecular pathways involved in the evolution of ovarian serous carcinoma would have profound impact on our understanding of its pathogenesis thereby providing a rational basis for the development of new diagnostic tests and therapeutic strategies. Despite considerable efforts aimed at elucidating the molecular mechanisms of ovarian serous carcinoma, its pathogen-

esis is still poorly understood<sup>1</sup> largely because of the lack of an established model for its development. At present, the most widely held view is that ovarian serous carcinoma consists of a relatively homogeneous group of neoplasms that arise directly from transformation of the ovarian surface epithelium or inclusion cysts through a *de novo* process<sup>2</sup>, since definitive precursor lesions have not been detected. Our recent clinical and histopathological studies of a large series of serous neoplasms<sup>3-5</sup> have led to the recognition of a variant of serous carcinoma, designated "micropapillary serous carcinoma" (MPSC) with distinctive histopathological and clinical features. Most MPSCs are noninvasive and are frequently associated with serous borderline tumors (SBTs) also referred to as atypical proliferative serous tumors, a benign form of serous neoplasms.<sup>5</sup> Histological transitions from SBTs to noninvasive MPSCs can be observed as well as areas of infiltrative growth (stromal invasion) immediately adjacent to the MPSC component of these neoplasms (Figure 1A). The morphology of the invasive component resembles that of the noninvasive MPSC and can also be seen in frankly invasive low-grade serous carcinomas. We have designated such tumors as invasive MPSCs.<sup>3</sup> Thus, these neoplasms appear to represent a morphological spectrum ranging from a benign proliferative tumor (SBT or atypical proliferative serous tumor) through a noninvasive carcinoma (noninvasive MPSC) to a low-grade invasive carcinoma (invasive MPSC). Our preliminary clinical data indicate that MPSCs (both noninvasive and invasive) generally pursue an indolent course. The frequency of MPSC in the general population is not known, but data from our referral material and a population-based study of noninvasive MPSCs<sup>6</sup> suggest that the prevalence is around 20 to 25% of all ovarian serous tumors. In contrast to invasive MPSCs, conventional serous carcinomas present as high-grade, aggressive neoplasms that evolve rapidly (Figure 1B). The aim of this study was to

Supported by the Richard TeLinde Research Endowment from the Department of Gynecology and Obstetrics and the American Cancer Society, and The Johns Hopkins University School of Medicine. Gad Singer was supported by the Swiss National Science Foundation.

Accepted for publication January 2, 2002.

Address reprint requests to Ie-Ming Shih, M.D., Ph.D., 418 N. Bond St., B-315, Baltimore, MD 21231. E-mail: ishih@jhmi.edu.





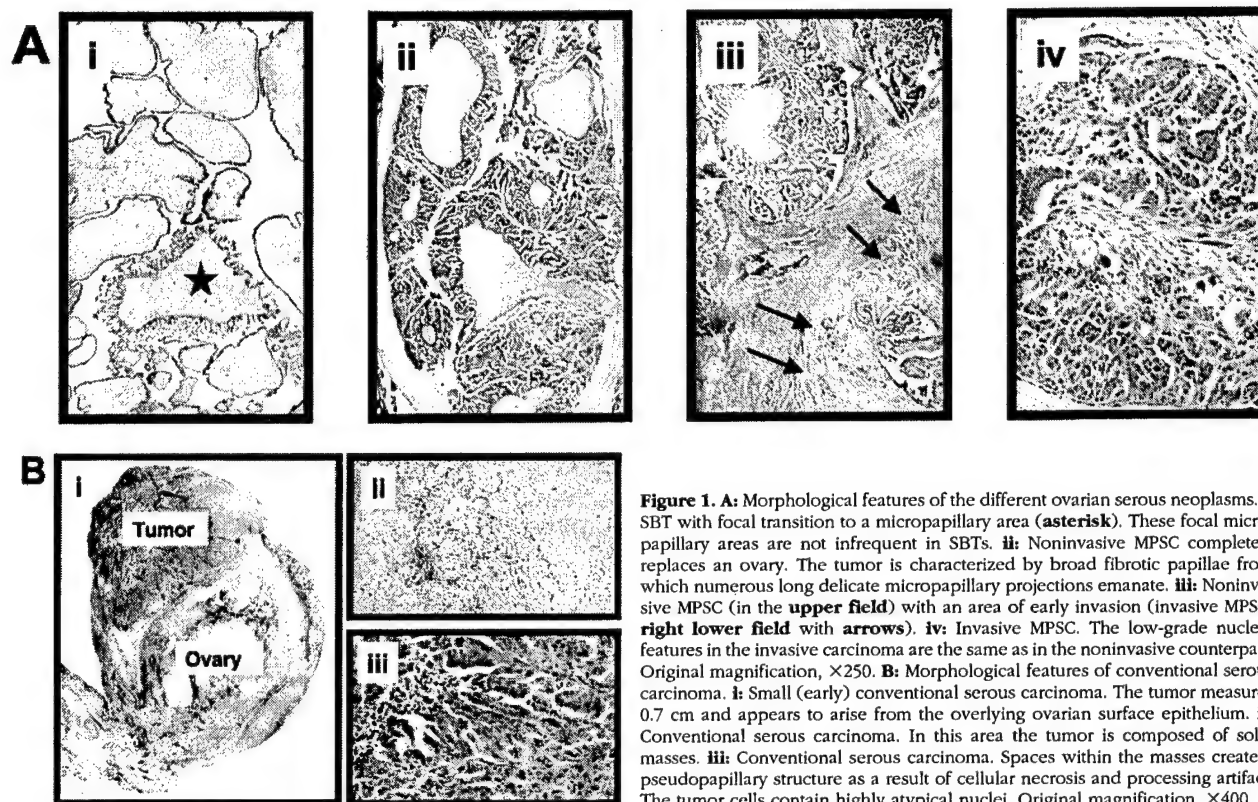

**Figure 1.** A: Morphological features of the different ovarian serous neoplasms. **i:** SBT with focal transition to a micropapillary area (asterisk). These focal micropapillary areas are not infrequent in SBTs. **ii:** Noninvasive MPSC completely replaces an ovary. The tumor is characterized by broad fibrotic papillae from which numerous long delicate micropapillary projections emanate. **iii:** Noninvasive MPSC (in the upper field) with an area of early invasion (invasive MPSC; right lower field with arrows). **iv:** Invasive MPSC. The low-grade nuclear features in the invasive carcinoma are the same as in the noninvasive counterpart. Original magnification,  $\times 250$ . B: Morphological features of conventional serous carcinoma. **i:** Small (early) conventional serous carcinoma. The tumor measures 0.7 cm and appears to arise from the overlying ovarian surface epithelium. **ii:** Conventional serous carcinoma. In this area the tumor is composed of solid masses. **iii:** Conventional serous carcinoma. Spaces within the masses create a pseudopapillary structure as a result of cellular necrosis and processing artifact. The tumor cells contain highly atypical nuclei. Original magnification,  $\times 400$ .

analyze the molecular genetic changes including K-ras mutation and allelic status of different chromosomes in these morphologically distinct ovarian serous neoplasms.

There are a variety of problems associated with traditional mutational analysis and determination of allelic status in ovarian serous tumors. These include abundant stromal contamination in tumors which can obscure tumor-associated genetic changes (Figure 1A), artifactual enrichment for one allele due to limited amounts of DNA purified from microdissected lesions, and DNA degradation of the larger microsatellite alleles which can confound the analysis of allelic status when microsatellite markers and paraffin tissue are used.<sup>7</sup> To overcome these problems, we used a newly developed technique termed digital polymerase chain reaction (PCR) analysis, in which alleles (wild-type/mutant alleles or maternal/paternal alleles) are directly and precisely counted, one by one.<sup>8-11</sup> A rigorous statistical method is then used to conclude whether mutation or allelic imbalance is present in the background of normal DNA.<sup>8-11</sup>

## Materials and Methods

### Tissues and Tumor DNA Samples

Formalin-fixed, paraffin-embedded tissue samples of 108 ovarian serous tumors were used for molecular genetic analysis. These cases were randomly retrieved from the surgical pathology files of The Johns Hopkins Hospital, Baltimore, Maryland and the consultation files of one of the authors (R.J.K.). All of the cases were re-reviewed by

three gynecological pathologists who concurred with the diagnoses before microdissection. We did not identify "well differentiated" non-MPSC among the serous carcinomas in this study. So called "moderately differentiated" serous carcinomas showed high-grade nuclear features and were included with "poorly differentiated" carcinomas as conventional serous carcinomas. The specimens included 24 SBTs (5 stage I, 8 stage II, and 11 stage III), 39 noninvasive MPSCs (16 stage I, 8 stage II, and 15 stage III), 22 invasive MPSCs (1 stage I, 1 stage II, 19 stage III, and 1 stage IV) and 23 conventional high-grade serous carcinomas (1 stage I, 2 stage II, 16 stage III, and 4 stage IV). The tumor areas and adjacent normal tissues were microdissected under an inverted microscope with the contamination from non-neoplastic cells estimated at 20 to 50% in the microdissected tumor component. DNA was purified and analyzed for mutational status of K-ras gene and allelic imbalance using digital PCR-based techniques.

### Digital Single Nucleotide Polymorphism Analysis for Allelic Imbalance

We used digital single nucleotide polymorphism (SNP) analysis to assess allelic status in tumors since this new method provides a reliable and quantitative measure of the proportion of variant sequences within a mixed DNA sample as always occurs in serous tumors. To perform digital SNP analysis, SNP markers on the chromosomes 1p, 5q, 8p, 18q, 22q and Xp were retrieved from the



**Table 1.** Analysis of K-Ras Mutations and Allelic Imbalance in Serous Ovarian Neoplasms

Histological pattern	K-ras	Chromosome					
		1p	5q	8p	18q	22q	Xp
SBTs ( <i>n</i> = 24)	12/24 (50)	1/22 (4)	4/24 (17)*	2/19 (10)	7/24 (29)	9/20 (45)	9/15 (60)
MPSCs ( <i>n</i> = 39)	14/39 (36)	5/38 (13) <sup>†</sup>	21/38 (55)*	10/37 (27)	17/39 (44)	15/30 (50)	14/27 (52)
Invasive MPSCs ( <i>n</i> = 22)	12/22 (54)	11/20 (55) <sup>†</sup>	11/17 (65)	8/21 (38)	8/19 (42)	10/16 (62)	10/17 (59)
CSCs ( <i>n</i> = 23)	0/23 (0)	15/21 (71)	20/23 (87)	18/22 (81)	14/22 (64)	13/19 (68)	7/16 (43)

The frequency of K-Ras mutations (%) and allelic imbalance (%) in SBTs, noninvasive MPSCs, invasive MPSCs, and CSCs are shown.  
\*, <sup>†</sup>, Differences with statistical significance (\*, *P* < 0.02 and <sup>†</sup>, *P* < 0.01; Student's *t* test and Mann-Whitney Rank-Sum test).

National Cancer Institute SNP map (<http://lpg.nci.nih.gov/html-snp/imagemap.html>). These chromosomal arms were selected based on their frequent losses in serous carcinomas as previously reported.<sup>12-15</sup> SNP markers within a 10 centimorgan interval were selected from each chromosomal arm. Using these markers, we were able to find at least one heterozygous SNP for each chromosomal arm in most specimens studied.

Digital SNP analysis was performed as previously described<sup>9-11</sup> with modification. In brief, DNA concentrations in the samples were first measured by the PicoGreen dsDNA quantitation kit (Molecular Probes, Eugene, OR) following the manufacturer's instructions to determine the amount of DNA to be included. DNA samples were diluted and distributed in the wells of a 384-well plate at approximately one genomic equivalent per two wells. In addition to all essential PCR reagents, the PCR cocktail contained a pair of molecular beacons (Gene Link, Thornwood, NY) along with an excess of reverse primer that allowed the generation of single-stranded DNA complementary to the molecular beacons. PCR was performed in a single step using the following protocol: 94°C (1 minute); 4 cycles of 94°C (15 seconds), 64°C (15 seconds), 70°C (15 seconds); 4 cycles of 94°C (15 seconds), 61°C (15 seconds), 70°C (15 seconds); 4 cycles of 94°C (15 seconds), 58°C (15 seconds), 70°C (15 seconds); 60 cycles of 94°C (15 seconds), 55°C (15 seconds), 70°C (15 seconds); 94°C (1 minute) and 60°C (5 minutes). The fluorescence intensity in each well was then measured in a Galaxy FLUOstar fluorometer (BMG Lab Technologies, Durham, NC) and the number of specific alleles in each sample was directly determined from the fluorescence measurements.

### Digital PCR Analysis for K-ras Mutations

K-ras mutations at codon 12 and 13 were analyzed using digital PCR and molecular beacons as described in previous reports.<sup>8,16</sup>

### Statistical Analysis

To determine whether there was statistical significance for allelic imbalance, we used the Sequential Probability Ratio test.<sup>9,10</sup> An allelic imbalance index was determined for each tumor as the number of chromosomal arms with allelic imbalance divided by the total number of chromosomal arms with informative markers. Differences between the allelic imbalance index in different groups and

the percentage of allelic imbalance in individual chromosomal arms in different groups were tested using the Student's *t*-test and the Mann-Whitney rank-sum test as appropriate. The correlation between tumor size in different groups and allelic imbalance index was assessed using Spearman's rank-order correlation.

### Results

K-ras mutations in codon 12 or 13 were found in 50% of SBTs, 36% of noninvasive, and 54% of invasive MPSCs (Table 1). In contrast, K-ras mutations were not found in any of the 23 conventional (high-grade) serous carcinomas examined.

Comparing SBTs to noninvasive and invasive MPSCs (Table 1 and Figure 2), revealed an increased allelic imbalance index in the progression from SBT to noninvasive MPSC (*P* < 0.01) and to invasive MPSC (*P* < 0.02). In particular, allelic imbalance of chromosome 5q was more frequently observed in noninvasive MPSCs compared to SBTs (*P* < 0.02) and allelic imbalance of chromosome 1p was more frequently found in invasive MPSCs compared to noninvasive MPSCs (*P* < 0.01). Identical allelic imbalance patterns and K-ras mutations were found in the areas of SBT and noninvasive MPSC, or in the areas of



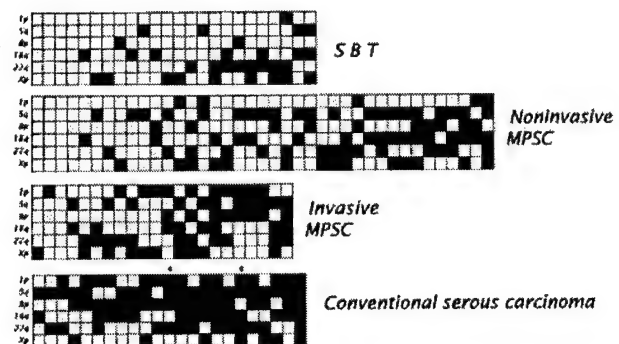

**Figure 2.** Summary of the results of allelic status in ovarian serous tumors. Each panel represents a group of serous tumors: SBT, noninvasive MPSC, invasive MPSC, and conventional serous carcinoma. Chromosomal arms in which the SNP markers are located are indicated on the left of each panel. In the vertical columns, each column represents one case. Black squares represent chromosomal arms in which allelic imbalance is identified based on the digital SNP analysis, while gray squares represent chromosomal arms in which both alleles were in balance. Blank squares indicate chromosomal arms that cannot be evaluated because the allelic ratio in the SPRT analysis does not achieve a statistically significant difference or because all SNP markers tested are uninformative in the normal tissue. The very small conventional serous carcinomas (maximal dimension 0.6 and 0.7 cm) are marked with asterisks.

**Table 2.** K-ras Mutational Status and Allelic Imbalance in Bilateral Noninvasive and Invasive MPSCs

	Case no.															
	1R	1L	2R	2L	3R	3L	4R	4L	5R	5L	6R	6L	7R	7L	8R	8L
K-ras status (codon with mutation)	wt	GCT (12)	GAT (12)	IGC (13)	wt	GAT (12)	IGT (12)	wt	wt	wt	AGC (13)	GAT (12)	wt	wt	wt	wt
Allelic imbalance	5q 18q Xp	5q 18q 22q	1p 5q 18q 22q Xp	8p 18q	5q 8p	5q 18q	5q 18q	5q 18q Xp	22q Xp	Xp	5q 22q	5q 18q	22q	18q Xp	1p 5q	5q 8p 18q Xp

	Case no.															
	9R	9L	10R	10L	11R	11L	12R	12L	13R	13L	14R	14L	15R	15L	16R	16L
K-ras status	wt	wt	IGT (12)	wt	AGC (13)	wt	GAC (13)	wt	GAC (13)	GAC (13)	wt	GAC (13)	wt	wt	wt	wt
Allelic imbalance	No	8p 22q	1p 8p 22q	18q 22q Xp	5q 18q 22q	5q 8p 22q	5q 18q 22q Xp	5q 8p 18q 22q	1p Xp	1p Xp	1p	1p 8p 22q	22q Xp	5q 22q Xp	5q 18q 22q Xp	5q 22q Xp

Corresponding case numbers indicate the same patients. Noninvasive MPSCs are the cases 1 to 11, invasive MPSCs are the cases 12 to 16. R, right; L, left; no, no allelic imbalance.

noninvasive and invasive MPSC in the 34 tumors containing two components representing stages in progression (SBTs and noninvasive MPSCs or noninvasive and invasive MPSCs). There was no correlation between the allelic imbalance index and the size of the tumors in the different groups. Conventional serous carcinomas showed a high level of allelic imbalance in almost all of the investigated tumors irrespective of their size (Figure 2).

Sixteen patients with noninvasive MPSCs (cases 1 to 11) and invasive MPSCs (cases 12 to 16) presented with tumors in both ovaries. These bilateral tumors were of similar size and had a similar gross and microscopic appearance. Comparison of the tumors involving both ovaries in these patients revealed that 15 (94%) of 16 had a discordant pattern of K-ras mutation or allelic imbalance (Table 2).

## Discussion

By stratifying ovarian serous carcinomas into two histopathologically distinct groups, a low-grade carcinoma designated invasive micropapillary serous carcinoma with its putative precursors (SBT and noninvasive MPSC), and a high-grade carcinoma (conventional serous carcinoma), we were able to demonstrate that these neoplasms displayed very different and characteristic molecular genetic alterations.

First, K-ras mutations were found in nearly half of the invasive MPSCs and their putative precursors, but not in conventional serous carcinoma, suggesting that aberration in the K-ras signaling pathway may play an important role in the development of invasive MPSC. Previous studies of K-ras mutations in SBTs and ovarian serous carcinomas have differed in their findings and interpretation. Some have detected K-ras mutations in SBTs but not in carcinoma and concluded that they are unrelated<sup>17</sup> whereas others have detected them in nearly 40% of SBTs and 30% of serous carcinomas and concluded that

SBTs may be precursors of serous carcinoma.<sup>18</sup> Since MPSC (noninvasive and invasive) was not recognized as a distinct entity in these studies, their results cannot be directly compared to ours. Second, we found that the allelic imbalance index gradually increased from SBTs to noninvasive and then to invasive MPSCs. In contrast, all conventional serous carcinomas including the very earliest (tumors less than 0.8 cm confined to one ovary) showed high levels of allelic imbalance. Since the alterations on chromosomes 5q and 1p were not exclusively observed in noninvasive and invasive MPSCs, respectively, and can rarely be demonstrated in SBTs, it is likely that critical genetic alterations may precede the morphological changes. This view is further supported by the identical allelic imbalance patterns and K-ras mutations in the tumors containing different morphological stages of progression (SBTs and noninvasive MPSC or noninvasive and invasive MPSC). Third, our findings that nearly 95% of bilateral ovarian MPSCs have discordant patterns of K-ras mutation or allelic imbalance suggest that they develop independently, although divergent progression from the same early neoplastic lesion cannot be entirely excluded. This contrasts with conventional serous carcinomas in which bilateral tumors have been reported to be monoclonal in most cases.<sup>16</sup>

Clear-cut morphologically recognizable precursor lesions of conventional serous carcinomas are rarely observed. In our study, conventional serous carcinomas (including two tumors measuring 0.6 and 0.7 cm), showed massive, clonal allelic imbalance among the different chromosomal arms (Figure 2). This finding together with the morphological observations that early conventional serous carcinomas are high-grade<sup>19</sup> underlies the notion that they arise "de novo." It must be acknowledged, however, that the absence of morphologically established intermediate steps may be due to a higher rate of cellular proliferation resulting in rapid evolution to conventional serous carcinoma, obscuring discrete mor-



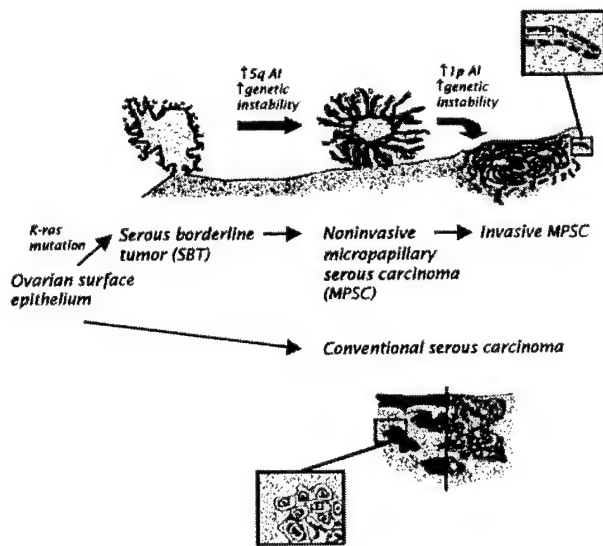

**Figure 3.** Schematic representation of the dualistic model depicting the development of ovarian serous carcinomas, the most common type of ovarian cancer. In one pathway invasive MPSC develops in a stepwise fashion from a SBT through a noninvasive stage of MPSC before becoming invasive. These tumors are associated with frequent K-ras mutations. Increased allelic imbalance of chromosome 5q is associated with the progression from SBT to MPSC and increased allelic imbalance of chromosome 1p with the progression from noninvasive to invasive MPSC. In the second pathway, conventional serous carcinoma, a high-grade neoplasm, exhibits a solid and/or pseudopapillary morphology and develops from the ovarian surface epithelium without morphologically recognizable intermediate stages. K-ras mutations have not been found in all these neoplasms tested.

phological intermediate stages. This is supported by a substantially higher Ki-67 nuclear labeling (proliferative) index in early conventional serous carcinoma as compared with SBT, noninvasive and invasive MPSC,<sup>20</sup> (and our unpublished data). Thus, the rapid progression of conventional serous carcinoma suggests that a profound loss of cell cycle regulation occurs very early in its development. This interpretation is supported by the finding of p53 mutations in small conventional serous carcinomas confined to the ovary and in adjacent "dysplastic" epithelium.<sup>21</sup> In contrast, p53 mutations have as yet not been detected in MPSC.<sup>4</sup> However, it should be noted that a comprehensive analysis of the pathogenesis of conventional serous carcinoma will require a large collaborative study since early tumors are rarely encountered.

In summary, the molecular findings in this study in conjunction with morphological data support the stratification of ovarian serous carcinomas into two distinct groups with two different pathways of tumorigenesis (Figure 3). In one pathway, a low-grade carcinoma (invasive MPSC) develops in a stepwise fashion from a SBT (atypical proliferative serous tumor) and then a noninvasive MPSC. This tumor and its precursors exhibit frequent K-ras mutations. As the precursors evolve into invasive MPSC they gradually acquire more genetic abnormalities. In the second pathway, a high-grade carcinoma (conventional serous carcinoma) develops by transformation from the ovarian surface epithelium or inclusion cysts without morphologically recognizable intermediate stages. These tumors, even early in their development, demonstrate wild-type K-ras and frequent allelic imbal-

ance. This proposed dualistic model is the first step in an attempt to elucidate the pathogenesis of serous ovarian carcinoma, but should not be construed as implying that other pathways of tumorigenesis do not exist. Future studies focusing on gene expression profiles and the early molecular genetic alterations of these two types of serous carcinomas will be necessary to further elucidate the molecular pathogenesis of ovarian serous carcinoma.

## Acknowledgments

We thank Drs. Bert Vogelstein and Tian-Li Wang at The Johns Hopkins Oncology Center for the critical comments.

## References

1. Dubeau L: Ovarian cancer. The Metabolic and Molecular Bases of Inherited Disease. Edited by CR Scriver, AL Beaudet, WS Sly, D Valle, B Childs, KW Kinzler, B Vogelstein. New York, McGraw-Hill, 2001, pp 1091-1096
2. Auerberg N, Edelson MI, Mok SC, Johnson SW, Hamilton TC: The biology of ovarian cancer. *Semin Oncol* 1998, 25:281-304
3. Seidman JD, Kurman RJ: Subclassification of serous borderline tumors of the ovary into benign and malignant types: a clinicopathologic study of 65 advanced stage cases. *Am J Surg Pathol* 1996, 20:1331-1345
4. Katabuchi H, Tashiro H, Cho KR, Kurman RJ, Hedrick Ellenson L: Micropapillary serous carcinoma of the ovary: an immunohistochemical and mutational analysis of p53. *Int J Gynecol Pathol* 1998, 17: 54-60
5. Burks RT, Sherman ME, Kurman RJ: Micropapillary serous carcinoma of the ovary: a distinctive low-grade carcinoma related to serous borderline tumors. *Am J Surg Pathol* 1996, 20:1319-1330
6. Slomovitz BM, Caputo TA, Economos K, Gretz H: Non-invasive ovarian proliferations with micropapillary architecture are part of the spectrum of serous borderline tumor. *Mod Pathol* 2001, 14:146A
7. Liu J, Zabarovska VI, Braga E, Alimov A, Klien G, Zabarovsky ER: Loss of heterozygosity in tumor cells requires re-evaluation: the data are biased by the size-dependent differential sensitivity of allele detection. *FEBS Lett* 1999, 462:121-128
8. Vogelstein B, Kinzler KW: Digital PCR. *Proc Natl Acad Sci USA* 1999, 96:9236-9241
9. Shih IM, Zhou W, Goodman SN, Lengauer C, Kinzler KW, Vogelstein B: Evidence that genetic instability occurs at an early stage of colorectal tumorigenesis. *Cancer Res* 2001, 61:818-822
10. Zhou W, Galizia G, Goodman SN, Romans KE, Kinzler KW, Vogelstein B, Choti MA, Montgomery EA: Counting alleles reveals a connection between chromosome 18q loss and vascular invasion. *Nature Biotechnol* 2001, 19:78-81
11. Shih IM, Wang TL, Traverso G, Romans K, Hamilton SR, Ben-Sasson S, Kinzler KW, Vogelstein B: Top-down morphogenesis of colorectal tumors. *Proc Natl Acad Sci USA* 2001, 98:2640-2645
12. Zborovskaya I, Gasparian A, Karseladze A, Elcheva I, Trofimova E, Driouch K, Trassard M, Tatosyan A, Lidereau R: Somatic genetic alterations (LOH) in benign, borderline and invasive ovarian tumours: intratumoral molecular heterogeneity. *Int J Cancer* 1999, 82:822-826
13. Cliby W, Ritland S, Hartmann L, Dodson M, Halling KC, Keeney G, Podratz KC, Jenkins RB: Human epithelial ovarian cancer allelotypic. *Cancer Res* 1993, 53:2393-2398
14. Dodson MK, Hartmann LC, Cliby WA, DeLacey KA, Keeney GL, Ritland SR, Su JQ, Podratz KC, Jenkins RB: Comparison of loss of heterozygosity patterns in invasive low-grade and high-grade epithelial ovarian carcinomas. *Cancer Res* 1993, 53:4456-4460

15. Iwabuchi H, Sakamoto M, Sakunaga H, Ma YY, Carcangiu ML, Pinkel D, Yang-Feng TL, Gray JW: Genetic analysis of benign, low-grade, and high-grade ovarian tumors. *Cancer Res* 1995, 55:6172-6180
16. Shih IM, Yan H, Speyrer D, Shmookler BM, Sugarbaker PH, Ronnett BM: Molecular genetic analysis of appendiceal mucinous adenomas in identical twins, including one with pseudomyxoma peritonei. *Am J Surg Pathol* 2001, 25:1095-1099
17. Caduff RF, Svoboda-Newman SM, Ferguson AW, Johnston CM, Frank TS: Comparison of mutations of Ki-RAS and p53 immunoreactivity in borderline and malignant epithelial ovarian tumors. *Am J Surg Pathol* 1999, 23:323-328
18. Mok SC, Bell DA, Knapp RC, Fishbaugh PM, Welch WR, Muto MG, Berkowitz RS, Tsao SW: Mutation of K-ras protooncogene in human ovarian epithelial tumors of borderline malignancy. *Cancer Res* 1993, 53:1489-1492
19. Bell DA, Scully RE: Early de novo ovarian carcinoma: a study of fourteen cases. *Cancer* 1994, 73:1859-1864
20. Garzetti GG, Ciavattini A, Goteri G, De Nictolis M, Stramazzotti D, Lucarini G, Biagini G: Ki67 antigen immunostaining (MIB 1 monoclonal antibody) in serous ovarian tumors: index of proliferative activity with prognostic significance. *Gynecol Oncol* 1995, 56:169-174
21. Pothuri B, Leitao M, Barakat R, Akram M, Bogomolny F, Olvera N, Lin O: Genetic analysis of ovarian carcinoma histogenesis. *Gynecol Oncol* 2001, 80:277

## Mutational Analysis of K-ras Segregates Ovarian Serous Carcinomas into Two Types: Invasive MPSC (Low-grade Tumor) and Conventional Serous Carcinoma (High-grade Tumor)

Gad Singer, M.D., Ie-Ming Shih, M.D., Ph.D., Alexander Truskinovsky, M.D., Haldun Umudum, M.D., and Robert J. Kurman, M.D.

**Summary:** We previously proposed a dualistic model for ovarian serous carcinogenesis. One pathway involves the stepwise development of invasive micropapillary serous carcinoma (MPSC) from serous borderline tumor (atypical proliferative serous tumor) to noninvasive and then invasive MPSC. The carcinomas that develop in this fashion are characterized by low-grade nuclei and frequent K-ras mutations. They generally pursue an indolent course. In the other pathway conventional serous carcinoma (CSC) develops *de novo* from the ovarian surface epithelium without what appears to be intermediate stages. These tumors display high-grade nuclei, wild-type K-ras, and are very aggressive. Some of these CSCs display micropapillary architecture and simulate invasive MPSCs. This raises the possibility that these CSCs develop from an invasive MPSC. To address this question we reviewed 31 moderately and poorly differentiated CSCs and identified 7 with morphological features of invasive MPSC. These seven tumors exhibited micropapillary architecture in at least 25% of the tumor but contained high-grade nuclei. The 31 tumors were assessed for K-ras mutations using digital polymerase chain reaction-based analysis. Despite their micropapillary architecture, all 7 CSCs with micropapillary features contained wild-type K-ras as did the other 24 pure CSCs. The results indicate that CSCs with micropapillary features are not derived from invasive MPSCs. The molecular findings also support the view that ovarian serous carcinomas should be graded as low- and high-grade tumors.

**Key Words:** Ovary—Serous carcinoma—Morphology—Genetics—K-ras.

### INTRODUCTION

Recent clinicopathologic studies of a large series of ovarian serous tumors in our laboratory (1-3) suggested that there are two types of serous carcinoma, invasive micropapillary serous carcinoma (MPSC) and conventional serous carcinoma (CSC). Invasive MPSCs are often associated with noninvasive MPSCs, which are in turn frequently associated with serous borderline tumors

(atypical proliferative serous tumor [APST]). Moreover, transitions from APSTs to noninvasive MPSCs to invasive MPSCs can be observed. This led us to conclude that APSTs are the precursor of MPSCs (1). In contrast, it has been proposed that the usual type of serous carcinoma that we designate "conventional serous carcinoma" develops *de novo* from the surface epithelium of the ovary or from inclusion cysts (4). Invasive MPSCs, like their noninvasive counterparts, show mild nuclear atypia (grade 1 and occasionally grade 2) and low mitotic activity, whereas CSCs display marked nuclear atypia, abundant mitotic activity, and abnormal mitotic figures (1). Clinically, invasive MPSCs generally pursue an indolent course in contrast to CSCs that present as high-grade, high-stage tumors, which pursue an aggressive course (unpublished data).

From the Departments of Pathology (G.S., I.M.S., A.T., H.U., R.J.K.) and Gynecology and Obstetrics (R.J.K.), The Johns Hopkins University School of Medicine, Baltimore, Maryland. Hava Hastanesi Patoloji Lab (H.U.). Etimesgut Ankara, Turkey.

Address correspondence and reprint requests to Robert J. Kurman, M.D., Department of Pathology, The Johns Hopkins Medical Institutions, 401 N. Broadway, Room 2270, Baltimore, MD 21231.

Molecular genetic studies reveal that the progression to invasive MPSC is characterized by the gradual acquisition of increasing genetic abnormalities, which corresponds morphologically to increasing cellular proliferation and architectural complexity (APST to noninvasive MPSC) and a high frequency of K-ras mutations (5). In contrast, CSCs, even early in their development, demonstrate a high level of allelic imbalance and wild-type K-ras (5). Morphologically even the earliest stage I CSCs are similar to advanced stage tumors. Thus, the morphologic, clinical, and molecular data indicate that CSCs and invasive MPSCs are distinctive neoplasms. Some serous carcinomas with high-grade nuclei and abundant mitotic activity, however, display micropapillary architecture and simulate invasive MPSC suggesting that they are derived from invasive MPSCs. This raises the possibility that these CSCs may have a behavior that differs from the usual CSC that lacks micropapillary architecture. This study was undertaken to analyze these tumors for K-ras mutations and compare the results to pure CSC and invasive MPSC to determine whether progression of MPSC to CSC can occur. We used a newly developed technique to analyze K-ras mutation to avoid the problem of stromal contamination in microdissected tissue samples (5,6,7). An understanding of the molecular characteristics of the different types of ovarian serous carcinomas would shed light on their pathogenesis, which in turn would be important for the development of new techniques for early detection and treatment.

## METHODS

### Tissues and Tumor DNA Samples

Thirty-one cases of moderately or poorly differentiated ovarian serous carcinomas were randomly selected from the surgical pathology files of the Johns Hopkins Hospital and compared to a group of 22 invasive MPSCs investigated in a previous study (5). Formalin-fixed, paraffin-embedded tissue samples of these 31 ovarian carcinomas were used for the molecular genetic analysis. Three gynecologic pathologists (R.J.K., I.M.S., and G.S.) reviewed the 31 tumors and graded them as moderately or poorly differentiated using previously published criteria (1). Seven of 31 tumors displayed prominent micropapillary architecture and were interpreted as combined invasive MPSC and CSC. They were characterized by areas showing a labyrinth-like proliferation of micropapillae containing little or no discernible connective tissue cores or micropapillae emanating from broad papillary cores (Fig. 1). The neoplastic cells in the micropapillary areas and the other parts of the tumor contained high-grade nuclei with prominent nucleoli and had

a high mitotic activity (Fig. 1B) including abnormal mitotic figures. For comparison, the morphological findings of an invasive MPSC are shown in Fig. 2. To qualify for inclusion in the study at least 25% of the tumor had to display micropapillary architecture. Areas of the tumors displaying micropapillary features and areas of CSC were microdissected under an inverted microscope with the contamination from nonneoplastic cells estimated to be <30% in the microdissected tumor component. DNA was purified using a Qiaquick PCR purification kit (Qiagen, Valencia, CA) and analyzed for mutational status of K-ras gene using digital polymerase chain reaction (PCR)-based techniques.

### Digital PCR Analysis for K-ras Mutations

K-ras mutations at codon 12 and 13 were analyzed using digital PCR and molecular beacons as described in previous reports (5,6,7). PCR was performed in seven volumes in 384-well PCR plates containing PCR master mixture and one-half genome equivalent of DNA. Molecular beacons (fluorescently labeled oligonucleotides) were designed to discriminate wild-type (green-fluorescence labeled) from mutant K-ras (red-fluorescence labeled) sequences at codons 12 and 13. The molecular beacons were added to each well of the plate. The plate was then placed in a thermal cycler for amplification. After PCR amplification, the fluorescence intensity was measured in a Galaxy FLUOstar fluorometer (BMG Lab Technologies, Durham, NC). Based on the red/green ratio, the status of K-ras was determined (5,6,7). Direct DNA sequencing was applied to confirm the type of K-ras mutation in mutant PCR products. DNA from the wells of PCR plates was purified using a Qiaquick PCR purification kit (Qiagen). The primer used for sequencing was 5'-CATTATTTTATTATAAG GCCTGC-3'. Analysis of nucleotide sequence was performed using fluorescently labeled, Applied Biosystems Big Dye terminators and an Applied Biosystems 377 automated sequencer (Applied Biosystems, Foster City, CA).

## RESULTS

Based on digital PCR analysis, K-ras mutations at codons 12 and 13 were not found in any area of the seven serous carcinomas with micropapillary features. Similarly, the 24 CSCs (moderately or poorly differentiated) without micropapillary features contained wild-type K-ras (Table 1).

## DISCUSSION

The results of this study show that CSCs with micropapillary features contain wild-type K-ras in contrast to



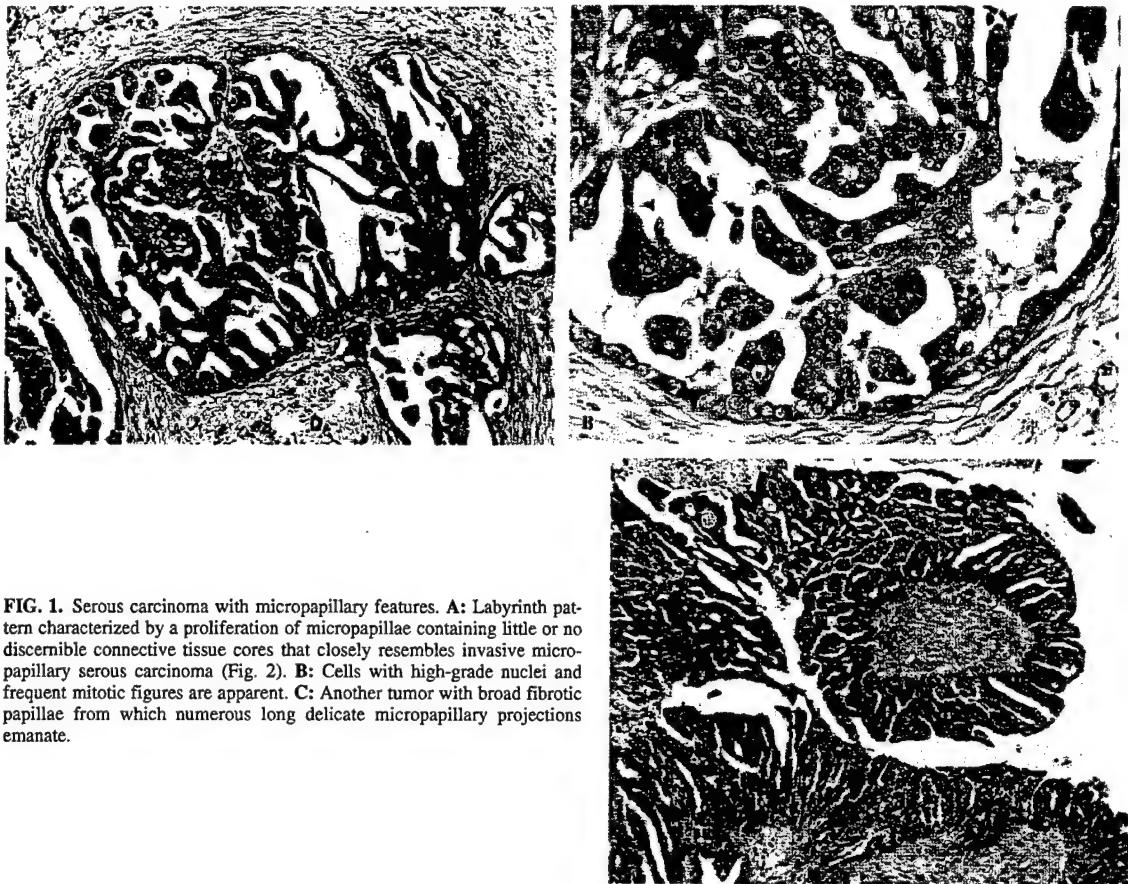

FIG. 1. Serous carcinoma with micropapillary features. A: Labyrinth pattern characterized by a proliferation of micropapillae containing little or no discernible connective tissue cores that closely resembles invasive micropapillary serous carcinoma (Fig. 2). B: Cells with high-grade nuclei and frequent mitotic figures are apparent. C: Another tumor with broad fibrotic papillae from which numerous long delicate micropapillary projections emanate.

invasive MPSCs in which K-ras mutations occur in 54% of cases (5). Thus, it is unlikely that CSCs with micropapillary features are derived from MPSCs. Instead, invasive MPSC, a low-grade carcinoma, and CSC including those with micropapillary architecture, a high-grade carcinoma, appear to develop independently. It is conceivable that transformation of an invasive MPSC to CSC occurs rapidly, obscuring an underlying MPSC component, but this seems rare because we found no K-ras mutations in 31 CSCs in this study and 23 CSCs in our previous report (4).

The molecular genetic findings in this study have implications that extend beyond the pathogenesis of ovarian serous carcinoma. They raise issues concerning the definition of invasive MPSC and the grading of ovarian serous carcinoma in general. Although we have previously described the morphological features that characterize noninvasive MPSC, the morphological characterization of invasive MPSC was not as clearly defined. Because serous carcinomas with micropapillary architecture but

with high-grade nuclei share the same molecular genetic profile as CSCs, at least from the standpoint of their K-ras status, the diagnosis of invasive MPSC should be reserved for tumors with a micropapillary architecture, low-grade nuclei (mostly grade 1 and occasionally grade 2), and low mitotic activity. The vast majority of low-grade serous carcinomas that we have encountered display the morphological features of invasive MPSCs. Tumors with micropapillary architecture and high-grade nuclei should be classified as CSC. Using these criteria, ovarian serous carcinomas can be graded as low-grade (invasive MPSCs) or high-grade (combining moderately and poorly differentiated serous carcinomas). Both moderately and poorly differentiated carcinomas contain wild-type K-ras (Table 1), which tentatively supports combining them into a single high-grade category. It should be emphasized, however, that because only K-ras was studied, it is possible that molecular studies in the future may show that there are other molecular changes that distinguish moderately and poorly differentiated

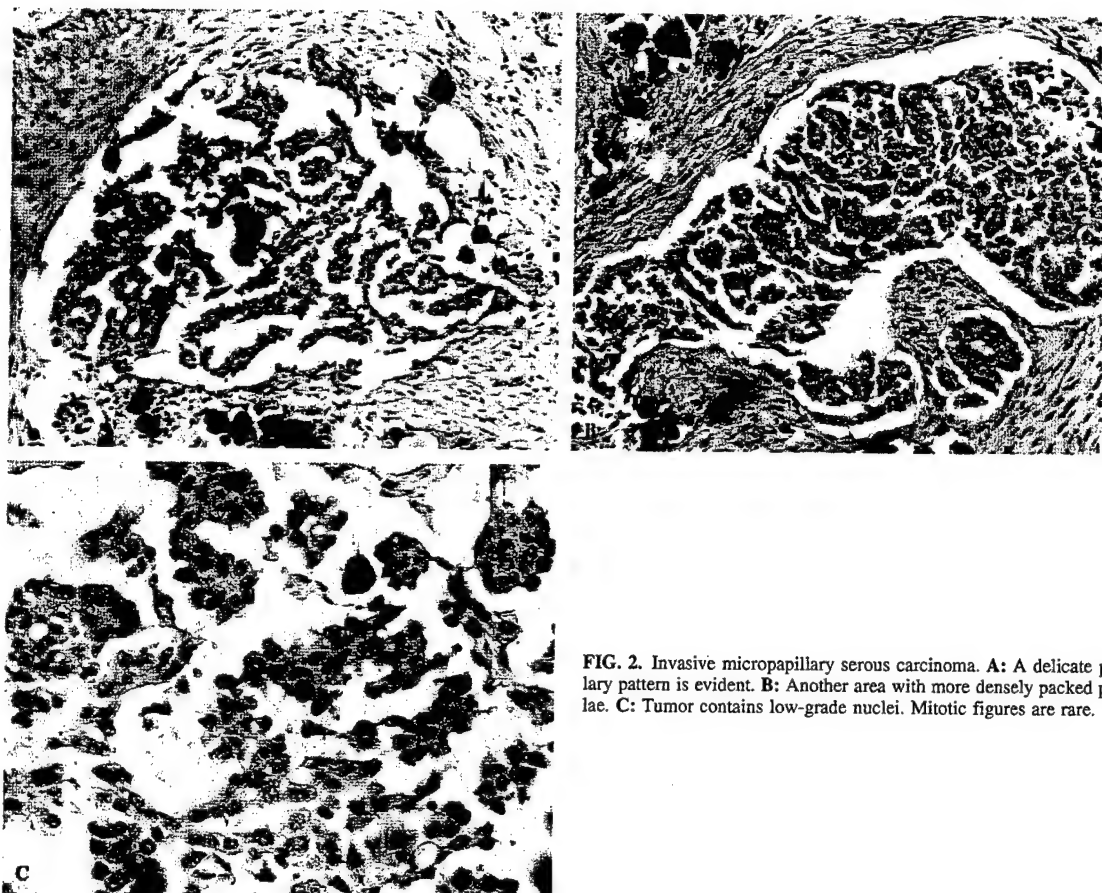

FIG. 2. Invasive micropapillary serous carcinoma. A: A delicate papillary pattern is evident. B: Another area with more densely packed papillae. C: Tumor contains low-grade nuclei. Mitotic figures are rare.

CSC. It also will be necessary to demonstrate that there are no significant differences in the behavior of moderately compared to poorly differentiated serous carcinomas to justify combining them into one group. Our preliminary data indicate that MPSCs generally pursue an indolent course compared with moderately and poorly differentiated CSCs, which pursue an aggressive course.

TABLE 1. *K-ras* status of invasive MPSCs, CSCs with MPSC features, and pure CSC

Tumor	No. of cases	No. of cases (%) with <i>K-ras</i> mutation
Invasive MPSCs	22	12 (54%)
CSCs with MPSC features	7	0
Pure CSCs		
Moderately differentiated	13*	0
Poorly differentiated	34**	0

\* The results in two of these cases were previously reported (4).

\*\* The results in 21 of these cases were previously reported (4).

MPSCs, micropapillary serous carcinomas; CSCs, conventional serous carcinomas.

In addition, advanced stage invasive MPSCs do not seem to respond to chemotherapy, i.e., platinum-based chemotherapy the way CSCs do (unpublished data).

## CONCLUSION

The molecular findings, specifically *K-ras* status reported in this study, support the view that invasive MPSCs and CSCs, including those with micropapillary architecture, are distinct entities that develop along different pathways. Our results also provide a starting point for the consideration of a binary grading system for serous carcinoma based on their molecular profiles.

**Acknowledgments:** This study was supported by the Richard TeLinde Research Endowment from the Department of Gynecology and Obstetrics, The Johns Hopkins University School of Medicine, The American Cancer Society, and by the Swiss National Science Foundation (G.S.).



## REFERENCES

1. Burks RT, Sherman ME, Kurman RJ. Micropapillary serous carcinoma of the ovary. A distinctive low-grade carcinoma related to serous borderline tumors. *Am J Surg Pathol* 1996;20:1319-30.
2. Seidman JD, Kurman RJ. Subclassification of serous borderline tumors of the ovary into benign and malignant types. A clinico-pathologic study of 65 advanced stage cases. *Am J Surg Pathol* 1996;20:1331-45.
3. Bell KA, Smith Sehdev AE, Kurman RJ. Refined diagnostic criteria for implants associated with ovarian atypical proliferative serous tumors (borderline) and micropapillary serous carcinomas. *Am J Surg Pathol* 2001;25:419-32.
4. Bell DA, Scully RE. Early de novo ovarian carcinoma. A study of fourteen cases. *Cancer* 1994;73:1859-64.
5. Singer G, Kurman RJ, Chang H-W, Cho SKR, Shih I-M. Diverse tumorigenic pathways in ovarian serous carcinoma. *Am J Pathol* 2002;160:1223-8.
6. Vogelstein B, Kinzler KW. Digital PCR. *Proc Natl Acad Sci USA* 1999;96:9236-41.
7. Shih IM, Yan H, Speyrer D, Shmookler BM, Sugarbaker PH, Ronnett BM. Molecular genetic analysis of appendiceal mucinous adenomas in identical twins, including one with pseudomyxoma peritonei. *Am J Surg Pathol* 2001;25:1095-9.

# **HLA-G is a potential tumor marker in malignant ascites**

*Gad Singer, Vera Rebmann, Yu-Chi Chen, Hsu-Tai Liu, Syed Z. Ali, Jochen Reinsberg, Michael T. McMaster, Kerstin Pfeiffer, Daniel W. Chan, Eva Wardelmann, Hans Grosse-Wilde, Robert J. Kurman, and Ie-Ming Shih*

*Affiliations of authors: Gad Singer, Yu-Chi Chen, Chih-Chien Cheng, Daniel W. Chan, Robert J. Kurman, and Ie-Ming Shih: Department of Pathology; Hsu-Tai Liu: Department of Epidemiology, Johns Hopkins University Medical Institutions, Baltimore MD, USA; Vera Rebmann and Hans Grosse-Wilde: Department of Immunology, University Hospital of Essen, FRG; Jochen Reinsberg and Kerstin Pfeiffer: Departments of Gynecology and Obstetrics; Eva Wardelmann: Department of Pathology, University of Bonn, FRG. Michael T. McMaster: Department of Stomatology, University of California, San Francisco CA, USA*

Correspondence to: Ie-Ming Shih, M.D., Ph.D. The Johns Hopkins Medical Institutions, 418 N. Bond St., Room B-315, Baltimore, MD 21231, USA (e-mail: [ishih@jhmi.edu](mailto:ishih@jhmi.edu); Phone: 410-502-774; Fax: 410-502-7943).

## **Abstract**

**Purpose:** Molecular approaches as supplements to cytological examination of malignant ascites may play an important role in the clinical management of cancer patients. Previous studies have demonstrated that HLA-G is a potential tumor-associated marker and that one of its isoforms, HLA-G5, produces a secretory protein. This study is to assess the clinical utility of secreted HLA-G levels in differential diagnosis of malignant ascites.

**Experimental Design:** In this study, we used ELISA to assess whether secretory HLA-G (sHLA-G) could serve as a marker of malignant peritoneal fluid in ovarian and breast carcinomas which represent the most common malignant tumors causing peritoneal ascites in women.

**Results:** Based on immunohistochemistry, 45 of 74 (61%) ovarian serous carcinomas and 22 of 88 (25%) invasive ductal carcinomas of the breast demonstrated HLA-G immunoreactivity ranging from 2% to 100% of the tumor cells. HLA-G staining was not detected in a wide variety of normal tissues including ovarian surface epithelium and normal breast tissue. RT-PCR demonstrated the presence of HLA-G5 isoform in all tumor samples expressing HLA-G. ELISA was performed to measure the sHLA-G in 42 malignant and 18 benign ascites supernatants. sHLA-G levels were significantly higher in malignant ascites than in benign controls ( $p < 0.001$ ). We found that the area under the receiver-operating characteristic (ROC) curve for sHLA-G was 0.95 for malignant versus benign ascites specimens. At 100% specificity, the highest sensitivity to detect a malignant ascites was 78% (95% CI, 68% - 88%) at a cutoff of 13 ng/ml.

**Conclusion:** Our findings suggest that measurement of sHLA-G is a useful molecular adjunct to cytology in the differential diagnosis of malignant versus benign peritoneal ascites.

## INTRODUCTION

Ascites and pleural ascites are commonly associated with a variety of infectious diseases, inflammatory disorders, cardiac, liver and renal diseases as well as benign and malignant neoplasms (1-3). Cytological examination of these ascites is performed in an effort to diagnose malignant tumors but the sensitivity of cytology has been estimated to be 60% at best (4). The low sensitivity may be due to small numbers of tumor cells in the ascites or the presence of a large amount of leukocytes, mesothelial cells and blood that can obscure the malignant cells. For example, inflammation which is often associated with a malignant ascites can result in reactive changes in mesothelial cells that make their morphological distinction from carcinoma cells extremely difficult (4). Thus, a molecular test that is able to distinguish malignant from benign ascites could have great diagnostic utility.

HLA-G is a non-classical MHC class I antigen that interacts with natural killer cells (5). HLA-G expression has not been detected in normal tissues except in trophoblast in placentas from early gestation (6-8). In contrast, HLA-G expression has been detected in several human cancers including melanoma, renal cell carcinoma, breast carcinoma, and large cell carcinoma of the lung (9-14). HLA-G expression in cancer cells has been shown to be important for the escape of immunosurveillance by host T-lymphocytes and NK-cells (6) (9-11, 15, 16). Recently, an HLA-G specific ELISA was developed to measure secretory or soluble HLA-G (sHLA-G), a product of an HLA-G5 isoform (17-19). Because HLA-G is not detected in normal adult tissues but is expressed by some carcinomas we hypothesized that detection of sHLA-G using the newly developed ELISA might be useful in the detection of cancer in peritoneal ascites. In this study, we tested this hypothesis by assessing the expression pattern of HLA-G in women with ovarian serous carcinomas and invasive ductal carcinomas of the breast because these are the most common malignant tumors in women

that produce ascites. We measured sHLA-G in peritoneal fluid supernatant to evaluate its potential as a marker for malignant ascites.

## **MATERIALS AND METHODS**

### **Tissue samples and peritoneal ascites specimens**

The acquisition of paraffin tissues and peritoneal ascites specimens was approved by the local Institutional Review Boards. A total of 180 formalin-fixed, paraffin-embedded tissue samples including 74 ovarian serous carcinomas, 88 breast invasive ductal carcinomas, 8 normal ovaries and 10 benign breast tissues were retrieved from the surgical pathology files. Peritoneal fluid specimens (3-5 ml) were obtained from cytopathology division of the University of Bonn, FRG and the Johns Hopkins Medical Institutions and they included 41 cytology confirmed malignant ascites samples (24 ovarian serous carcinomas and 17 breast carcinomas) and 19 cytology negative benign specimens in which the patients did not have concurrent malignant diseases. There was a cytology false negative specimen that was initially diagnosed by cytopathologists as benign but the patients had stage III ovarian cancer and the ascites sample contained ovarian serous carcinoma cells in culture (20). Thus, this sample was later classified into the ovarian cancer group in this study. The ascites samples were centrifuged at 2,000g for 5 min within 6 hours after collection. The supernatant and cell pellets were aliquoted and frozen until use. All the specimens were obtained from female adult patients.

**Immunohistochemistry and Western blot analysis.** Expression of HLA-G was studied in surgical specimens using immunohistochemistry and Western blot analysis. Paraffin sections were used for immunohistochemistry with an HLA-G specific monoclonal antibody, 4H84 (1:600) which reacted to the denatured HLA-G heavy chain (6) followed by the avidin-biotin peroxidase method (8,15). The frequency of positive cells was estimated by randomly counting more than 500 tumor cells from 3 different high-power fields (x40). Western blot analysis was performed using the 4H84 antibody (1:1000) on 5 ovarian serous carcinomas that showed positive HLA-G immunostaining, 2 specimens of epithelium isolated from

ovarian serous cystadenomas, one primary culture from normal ovarian surface, one sample of normal ovarian tissue and one samples of isolated peripheral leukocytes. Similar amounts of total protein from each lysate were loaded and separated on 12% Tris-Glycine-SDS polyacrylamide gels (Novex, San Diego, CA) and electroblotted to Millipore Immobilon-P polyvinylidene difluoride membranes. Western blots were developed by chemiluminescence (Pierce, Rockford, IL).

**Reverse transcription PCR.** Reverse transcription (RT)-PCR was performed to validate the HLA-G expression and determine the isoforms expressed in a panel of 11 ovarian and 5 breast carcinomas using the protocol previously described (21). The assay was not performed in samples that stained negative for HLA-G antibody. The primer sequences for all HLA-G isoforms were: 5'-ggaagaggagacacggaaca-3' and 5'-gcagctccagtgtactacagc-3'. The primer sequences for HLA-G5 specific primers were: 5'-accgaccctgttaaagggtctt-3' and 5'-caatgtggctgaacaaaggagag-3'. Total RNA was purified and cDNA synthesized using standard protocols. Briefly, frozen tissues were minced and placed in the TRIzol reagent (Invitrogen, Carlsbad, CA). Total RNA was isolated and contaminating genomic DNA was removed using the DNA-free kit (Ambion, Austin, TX). cDNA was prepared using oligo dT primers and diluted for PCR. Hematoxylin and eosin stained sections were prepared from a portion of the frozen tumors and were reviewed by a surgical pathologist (I-MS) to confirm the diagnosis. The PCR products were separated by 2% agarose gels.

**Enzyme-linked immunosorbent assay (ELISA).** sHLA-G was measured using ELISA that has been previously described by us (18,19). Briefly, soluble HLA-A, B, C, E molecules (sHLA-I) were selectively depleted from samples using immunomagnetic beads (Dynabeads M280, Dynal, Hamburg, Germany) coupled with the monoclonal antibody TP25.99. The amount sHLA-G was measured in an ELISA format utilizing monoclonal antibody HC-A2 (1:1000 in phosphate buffer saline (PBS), pH 7.2) as the capture reagent. After blocking of

free binding sites with bovine serum albumin in PBS (2%), undiluted samples were added and incubated for 1 h at room temperature. Unbound antigens were removed by intensive washing with PBS-Tween (0.05%). Bound sHLA-G heavy chains were detected by the sequential addition of RaHLA-G antiserum (1:1000 dilution in PBS) and pox labeled mouse anti-rabbit IgG (1:1000), and substrate (0.075 %  $H_2O_2$ , 0.1 % ortho-phenylenediamine in 0.035 M citrate buffer, pH 5.0). The absorbance was measured at 490 nm (BIO-TEK Instruments, Winooski, VT, USA). The intra- and inter-assay variations were 3.5 % and 13.1 %, respectively. The sensitivity of the assay in detecting sHLA-G was 3 ng/ml. ELISA was performed in a blinded fashion.

### **Statistical Analysis**

The feasibility of using sHLA-G levels as a diagnostic tool for detecting malignant versus benign peritoneal ascites was assessed using the receiver-operating-characteristic (ROC) curve analysis. An ROC curve is a graphic presentation of the sensitivity against the false positive rate (1-specificity) and the areas under the ROC curves were measured to evaluate test performance at different thresholds of a diagnostic measure. Chi-square test (one-sided) of the medians was used to analyze the difference in sHLA-G levels in malignant versus benign ascites samples. 95% confidence intervals (CI) were estimated for the sensitivity of the HLA-G ELISA.



## **RESULTS**

### **Expression of HLA-G in ovarian and breast cancer tissues.**

Immunohistochemical analysis of ovarian and breast carcinomas revealed HLA-G immunoreactivity in 45 of 74 (61%) high-grade ovarian serous carcinomas and in 22 of 88 (25%) invasive ductal carcinomas of breast (Fig. 1). The positive tumor cells showed a discrete membranous staining pattern and the proportion of positive cells varied from 2% to 100% in any given specimen. HLA-G staining was not detected in normal tissues including ovarian surface epithelium, mammary ducts and lobules. We also assessed HLA-G immunoreactivity in benign ovarian and breast tumors. HLA-G expression was not detected in 8 ovarian serous cystadenomas, 12 ovarian borderline tumors (atypical proliferative serous tumors and non-invasive micropapillary serous carcinomas) and 10 intraductal hyperplasias of the breast. Only rare HLA-G positive tumor cells were identified in 2 of 10 intraductal carcinomas of breast. The specificity of HLA-G immunostaining was confirmed by Western blot analysis and RT-PCR as shown in Fig. 2. A 39 kD band corresponding to the HLA-G protein was identified in 5 ovarian serous carcinomas but not in 2 ovarian cystadenomas, ovarian surface epithelium and stroma. RT-PCR was performed in ovarian serous carcinomas and invasive ductal carcinomas of the breast using primers that amplified all HLA-G isoforms. The PCR products were isolated by electrophoresis to reveal a predominance of the HLA-G1 and G5 isoforms. HLA-G5 RNA transcript, a secretory isoform, was specifically amplified using the HLA-G5 specific primers in all 5 representative ovarian serous carcinomas and 2 invasive ductal carcinomas of breast that expressed HLA-G (Fig. 2). This finding prompted us to assess whether sHLA-G could be detected in peritoneal fluid samples in ovarian and breast cancer patients.

### **Measurement of sHLA-G in peritoneal ascites specimens.**

sHLA-G levels were measured in the supernatant of peritoneal ascites from 60 samples using ELISA. All but one malignant peritoneal ascites supernatant contained detectable

sHLA-G including one specimen that had been missed on cytology (20). In contrast, 7 of 18 benign specimens contained detectable but low levels of sHLA-G. As shown in Fig. 3, the levels of sHLA-G were significantly higher in malignant as compared to benign ascites ( $p < 0.001$ ). Among 11 benign ascites specimens with undetectable sHLA-G, 2 were obtained from patients with ovarian serous cystadenomas which could easily be confused with ovarian cancer on clinical examination. The remaining 7 benign samples with detectable sHLA-G were from patients with non-neoplastic diseases including liver, cardiac and renal diseases.

ROC curves were used to evaluate the performance of sHLA-G in detecting ovarian and breast cancer in ascites using multiple cutoff values. The area under the ROC curve was 0.95 in assessing sHLA-G levels as the diagnostic tool to detect ovarian and breast cancer. More specifically, the areas under the ROC curve were 0.99 and 0.90 for ovarian cancer versus benign samples and breast cancer versus benign samples, respectively (Fig. 4). Given 100% specificity, the highest sensitivity achieved to detect cancer was 78% (95% CI, 68% - 88%) at a cutoff of 13 ng/ml. The sensitivity to diagnose ovarian cancer and breast cancer was 84% (95% CI, 70%-98%) and 65% (95% CI, 42%-87%), respectively at this arbitrary cutoff. With a specificity of 94.4%, the sensitivity was 100% (95% CI, 100%) and 71% (95% CI, 49%-93%) for ovarian cancer and breast cancer, respectively.

Correlation of HLA-G expression in tissue or ascites cell pellets and the sHLA-G level in ascites supernatants was performed in 31 patients as the corresponding surgical specimens or cell pellets were available for analysis. In 21 malignant ascites samples with detectable sHLA-G, HLA-G expression was demonstrated in 12 tissue specimens and ascites cell pellets by immunohistochemistry or Western blot analysis (data not shown). In 10 benign ascites samples (5 with detectable sHLA-G), there was no HLA-G expression detectable in ascites cell pellets using Western blot analysis.

## DISCUSSION

The results of this study provide evidence that HLA-G is expressed in ovarian and breast carcinomas and that measurement of sHLA-G using ELISA is a highly sensitive technique to diagnose malignant peritoneal ascites. Ninety-eight percent of specimens with malignant cells identified by cytology had detectable sHLA-G levels. In addition, sHLA-G was detected in one specimen that was ultimately shown to be a false negative case by cytological examination. The areas under the ROC curve were 0.99 and 0.90 for ovarian cancer versus benign samples and breast cancer versus benign samples, respectively. The better performance of sHLA-G in detecting ovarian cancer as compared to breast cancer is consistent with our immunohistochemical findings that ovarian cancers express HLA-G more frequently than breast cancers.

How does HLA-G compare to other soluble tumor-associated markers in diagnosing malignant ascites? Several protein markers have been studied including CA125 (22), tissue polypeptide specific antigen, soluble interleukin-2 receptor alpha (23), soluble aminopeptidase N/CD13 (24), alpha-fetoprotein (25), carcinoembryonic antigen, CA 19-9, CA 15-3 (25) and several cytokines (26) but none are specific enough for cancer diagnosis because a variety of normal tissues, benign tumors and non-neoplastic diseases also express these markers (24)(27-28). Using a cutoff value to achieve >90% specificity in detecting malignant ascites, the sensitivity of these markers was generally very low and therefore unacceptable for clinical application. In contrast, HLA-G has very limited tissue distribution as only a subpopulation of trophoblast (intermediate trophoblast) is known to express this molecule (7,8) suggesting that sHLA-G would be more specific for cancer diagnosis. The findings in this study confirm this impression as the HLA-G ELISA achieved a sensitivity of 78% and a specificity of 100% for diagnosing malignant ascites at a cutoff of 13 ng/ml.

The finding that almost all malignant ascites samples contained detectable sHLA-G contrasted with the lower rate of HLA-G expression in the tumors based on immunohistochemistry as 61% of ovarian and only 25% of breast cancer tissue specimens were positive. In addition, some malignant ascites supernatants contained elevated sHLA-G levels while HLA-G immunoreactivity was not detected in the corresponding tissue specimens and cell pellets from ascites by immunohistochemistry. This discordant finding can be explained by the fact that HLA-G is only focally expressed in most tumors and therefore may be undetected in representative tissue specimens selected for immunostaining or immunoblotting. It is likely that carcinoma cells in ascitic fluid secrete sHLA-G into the peritoneal ascites, resulting in high sHLA-G levels. If only a few tumor cells are present in the peritoneal fluid they may not be detected by cytology. Although these are our favorite explanations, other possibilities albeit unlikely should be also pointed out. For example, sHLA-G is expressed by other tissues in response to malignant diseases. The low level of sHLA-G in benign ascites may be due to non-specific binding (background noise) of the antibody used in the ELISA. Alternatively, there may be unknown tissue resources that express sHLA-G and contribute to the low level of sHLA-G in ascites samples.

In summary, HLA-G is a tumor-associated molecule that is expressed by ovarian serous carcinoma and ductal carcinomas of the breast, the most common malignant tumors that produce ascites in women. Malignant ascites specimens contained much higher levels of sHLA-G than the benign ascites specimens. The detection of sHLA-G in ascitic fluid may provide a novel molecular approach to supplement cytological examination in the evaluation of peritoneal ascites. It should be noted that the sensitivity of sHLA-G ELISA to diagnose malignant ascites may not be as high as shown in this study as the threshold to distinguish benign and malignant ascites could be higher than 13 ng/ml after a larger number of benign samples are analyzed. In order for this new marker to have clinical utility, several issues

must be addressed. Although the sensitivity of sHLA-G ELISA in diagnosing malignant ascites in this study was 78% with 100% specificity, higher sensitivity would be desirable. Sensitivity could be improved by combining measurement of sHLA-G with other tumor-associated markers (20) (29). It will be necessary to compare the performance of the sHLA-G ELISA and routine cytological examination by testing a large number of cytology-negative but biopsy-positive samples. It will also be important to address how age, menopausal status, histological grade and other clinical parameters affect HLA-G levels in peritoneal ascites. Lastly, the potential use of sHLA-G in other body fluids such as plasma should be further investigated.

## REFERENCES

- (1) Senger DR, Galli SJ, Dvorak AM, Perruzzi CA, Harvey VS, Dvorak HF. Tumor cells secrete a vascular permeability factor that promotes accumulation of ascites fluid. *Science* 1983;219:983-5.
- (2) Nagy JA, Herzberg KT, Dvorak JM, Dvorak HF. Pathogenesis of malignant ascites formation: initiating events that lead to fluid accumulation. *Cancer Res* 1993;53:2631-43.
- (3) Garrison RN, Galloway RH, Heuser LS. Mechanisms of malignant ascites production. *J Surg Res* 1987;42:126-32.
- (4) Motherby H, Nadjari B, Friegel P, Kohaus J, Ramp U, Bocking A. Diagnostic accuracy of ascites cytology. *Diagn Cytopathol* 1999;20:350-7.
- (5) van der Ven K, Pfeiffer K, Skrablin S. HLA-G polymorphisms and molecule function-- questions and more questions-- a review. *Placenta* 2000;21 Suppl A:S86-92.

- (6) McMaster M, Zhou Y, Shorter S, Kapasi K, Geraghty D, Lim KH, Fisher SJ. HLA-G isoforms produced by placental cytotrophoblasts and found in amniotic fluid are due to unusual glycosylation. *J Immunol* 1998;160:5922-8.
- (7) McMaster MT, Librach CL, Zhou Y, Lim KH, Janatpour MJ, DeMars R, Kovats S, Damsky C, Fisher SJ. Human placental HLA-G expression is restricted to differentiated cytotrophoblasts. *J Immunol* 1995;154:3771-8.
- (8) Singer G, Kurman RJ, McMaster M, Shih I-M. HLA-G immunoreactivity is specific for intermediate trophoblast in gestational trophoblastic disease and can serve as a useful marker in differential diagnosis. *Am J Surg Pathol* 2002;26 (7):914-20.
- (9) Paul P, Rouas-Freiss N, Khalil-Daher I, Moreau P, Riteau B, Le Gal FA, Avril MF, Dausset J, Guillet JG, Carosella ED. HLA-G expression in melanoma: a way for tumor cells to escape from immunosurveillance. *Proc Natl Acad Sci U S A* 1998;95:4510-5.
- (10) Ibrahim EC, Guerra N, Lacombe MJ, Angevin E, Chouaib S, Carosella ED, Caignard A, Paul P. Tumor-specific up-regulation of the nonclassical class I HLA-G antigen expression in renal carcinoma. *Cancer Res* 2001;61:6838-45.
- (11) Urošević M, Kurrer MO, Kamarashev J, Mueller B, Weder W, Burg G, Stahel RA, Dummer R, Trojan A. Human leukocyte antigen G up-regulation in lung cancer associates with high-grade histology, human leukocyte antigen class I loss and interleukin-10 production. *Am J Pathol* 2001;159:817-24.
- (12) Polakova K, Russ G. Expression of the non-classical HLA-G antigen in tumor cell lines is extremely restricted. *Neoplasma* 2000;47:342-8.
- (13) Davies B, Hiby S, Gardner L, Loke YW, King A. HLA-G expression by tumors. *Am J Reprod Immunol* 2001;45:103-7.

- (14) Real LM, Cabrera T, Collado A, Jimenez P, Garcia A, Ruiz-Cabello F, Garrido F. Expression of HLA-G in human tumors is not a frequent event. *Int J Cancer* 1999;81:512-8.
- (15) Lefebvre S, Antoine M, Uzan S, McMaster M, Dausset J, Carosella ED, Paul P. Specific activation of the non-classical class I histocompatibility HLA-G antigen and expression of the ILT2 inhibitory receptor in human breast cancer. *J Pathol* 2002;196:266-74.
- (16) Urosevic M, Willers J, Mueller B, Kempf W, Burg G, Dummer R. HLA-G protein up-regulation in primary cutaneous lymphomas is associated with interleukin-10 expression in large cell T-cell lymphomas and indolent B-cell lymphomas. *Blood* 2002;99:609-17.
- (17) Paul P, Cabestre FA, Ibrahim EC, Lefebvre S, Khalil-Daher I, Vazeux G, Quiles RM, Bermond F, Dausset J, Carosella ED. Identification of HLA-G7 as a new splice variant of the HLA-G mRNA and expression of soluble HLA-G5, -G6, and -G7 transcripts in human transfected cells. *Hum Immunol* 2000;61:1138-49.
- (18) Rebmann V, Pfeiffer K, Passler M, Ferrone S, Maier S, Weiss E, Grosse-Wilde H. Detection of soluble HLA-G molecules in plasma and amniotic fluid. *Tissue Antigens* 1999;53:14-22.
- (19) Ugurel S, Rebmann V, Ferrone S, Tilgen W, Grosse-Wilde H, Reinhold U. Soluble human leukocyte antigen-G serum level is elevated in melanoma patients and is further increased by interferon-alpha immunotherapy. *Cancer* 2001;92:369-76.
- (20) Chang H-W, Ali SZ, Cho SKR, Kurman RJ, Shih I-M. Detection of allelic imbalance in ascitic supernatant by Digital SNP analysis. *Clin Cancer Res* 2002;8:2580-85.
- (21) Morrison TB, Weis JJ, Wittwer CT. Quantification of low-copy transcripts by continuous SYBR Green I monitoring during amplification. *Biotechniques* 1998;24:954-8, 60, 62.

- (22) Sevinc A, Sari R, Buyukberber S. Cancer antigen 125: tumor or serosal marker in case of ascites? Arch Intern Med 2001;161:2507-8.
- (23) Sedlacek P, Frydecka I, Gabrys M, Van Dalen A, Einarsson R, Harlozinska A. Comparative analysis of CA125, tissue polypeptide specific antigen, and soluble interleukin-2 receptor alpha levels in sera, cyst, and ascitic fluids from patients with ovarian carcinoma. Cancer 2002;95:1886-93.
- (24) van Hensbergen Y, Broxterman HJ, Hanemaaijer R, Jorna AS, van Lent NA, Verheul HMW, Pinedo HM, Hoekman K. Soluble aminopeptidase N/CD13 in malignant and nonmalignant ascites and intratumoral fluid. Clin Cancer Res 2002;8:3747-54.
- (25) Sari R, Yildirim B, Sevinc A, Bahceci F, Hilmioglu F. The importance of serum and ascites fluid alpha-fetoprotein, carcinoembryonic antigen, CA 19-9, and CA 15-3 levels in differential diagnosis of ascites etiology. Hepatogastroenterology 2001;48:1616-21.
- (26) Punnonen R, Teisala K, Kuoppala T, Bennett B, Punnonen J. Cytokine production profiles in the peritoneal fluids of patients with malignant or benign gynecologic tumors. Cancer 1998;83:788-96.
- (27) Shahab N. Tumor markers in malignant ascites. Arch Intern Med 2002;162:949-50.
- (28) Topalak O, Saygili U, Soy Turk M, Karaca N, Batur Y, Uslu T, Erten O. Serum, pleural ascites, and ascites CA-125 levels in ovarian cancer and nonovarian benign and malignant diseases: a comparative study. Gynecol Oncol 2002;85:108-13.
- (29) Shih I-M, Sokoll LJ, Chan DW: Tumor markers in ovarian cancer. In Diamandis EP, Fritsche H.A., Lilja H., Chan D.W., Schwartz MK, editor. Tumor markers physiology, pathobiology, technology and clinical applications. Philadelphia: AACCC Press, 2002, p. 239-52.



## **ACKNOWLEDGMENTS**

This study is supported in part by the US Department of Defense OC 010017 grant, the Richard TeLinde Research Fund from The Johns Hopkins University (JHU) School of Medicine, the JHU-American Cancer Society and the Swiss National Science Foundation (G.S.). The authors thank Mr. John Lauro at the Johns Hopkins Medical Institutions for his excellent technical support. This study is in memory of Dr. Frederick J. Montz of the Kelly Gynecologic Oncology Service at Johns Hopkins Hospital.

## Figure legends

### Figure 1

HLA-G expression based on immunohistochemistry in ovarian serous carcinomas and breast ductal carcinomas. HLA-G immunoreactivity is predominantly localized in the cell membrane of tumor cells (inset) in ovarian serous carcinoma and breast ductal carcinoma. There is no detectable HLA-G immunoreactivity in ovarian surface epithelium of normal ovary and normal breast tissue. The stromal cells and inflammatory cells are negative.

### Figure 2

Western blot analysis. A 39 kD band corresponding to HLA-G protein is demonstrated in all 5 ovarian serous carcinomas (SC) and the positive control, JEG3 choriocarcinoma cell line, but not in peripheral leukocytes (LC), normal ovarian stromal tissue (NO), ovarian surface epithelium (OSE), and cyst epithelium (cyst) from two ovarian serous cystadenomas. B. RT-PCR. HLA-G5 PCR products were present in 3 ovarian cancer tissues that express HLA-G using immunohistochemistry but not in 2 ovarian serous cysts which fail to show HLA-G immunostaining. M, 1 Kb DNA marker.

### Figure 3

Scatter plot showing sHLA-G concentrations in a total of 60 peritoneal ascites samples as determined by ELISA. All 25 ovarian cancer (OVCA) patients (open squares) and 16 out of 17 breast cancer (BRCA) patients (closed circles) have detectable HLA-G levels. The patient with malignant ascites but with a negative cytology is indicated with a long arrow. In contrast, 7 of 18 benign ascitic fluid samples in the age-matched control group (closed triangles) has a detectable but low HLA-G level. The two patients with cystadenomas are labeled with short arrows. As compared to benign group, the levels of sHLA-G are

significantly higher in ovarian ( $p<0.001$ ) and breast cancer groups ( $p<0.001$ ). The solid line indicates an arbitrary cutoff (13 ng/ml) to give 100% specificity in diagnosing malignant ascites.

#### **Figure 4**

Receiver-operating characteristic curve analysis based on 60 samples to assess the performance of sHLA-G levels in diagnosing malignant peritoneal ascites. The area under the ROC curve assessing sHLA-G levels as the diagnostic tool to detect ovarian and breast cancer is 0.95. Specifically, the areas under the ROC curve are 0.99 and 0.90 for ovarian cancer versus benign samples and breast cancer versus benign samples, respectively. O: ovarian cancer; B: breast cancer; OB: ovarian and breast cancer.